



International Journal of Current Research Vol. 7, Issue, 09, pp.20594-20596, September, 2015

CASE REPORT

SYNCHRONOUS TRANSITIONAL CELL CARCINOMA AND RENAL CELL CARCINOMA PRESENTING WITH HYDRONEPHROSIS: A RARE CASE REPORT

Nishat Afroz, *Divya Rabindranath, Nida Shamim, Azka Anees Khan and Senthil, P.

Department of Pathology, J.N. Medical College, Aligarh, India

ARTICLE INFO

Article History:

Received 26th June, 2015 Received in revised form 24th July, 2015 Accepted 18th August, 2015 Published online 30th September, 2015

Key words:

Synchronous, Renal cell, Transitional cell, Carcinoma, Hydronephrosis

ABSTRACT

The simultaneous occurrence of renal cell carcinoma (RCC) and transitional cell carcinoma (TCC) in the same kidney is unusual. We report a 60-year-old man with ipsilateral synchronous renal adenocarcinoma and renal pelvic transitional cell carcinoma with severe hydronephrosis and a huge staghorn calculus in the ipsilateral kidney. The patient was admitted to the hospital because of right flank pain and hematuria which he had had for 4 months. X-ray and USG revealed a huge stone in the renal pelvis and hydronephrosis of the right kidney and IVP suggested a non-functional kidney. Right radical nephrectomy was done. A section of the specimen revealed a renal cell carcinoma located at the middleof right kidney and a papillary transitional cell carcinoma arising from the renal pelvis. This is a rare case of combined renal malignancies presenting in an atypical manner as hydronephrosis.

Copyright © 2015 Nishat Afroz et al. This is an open access article distributed under the Creative Commons Attribution License, which permits unrestricted use, distribution, and reproduction in any medium, provided the original work is properly cited.

Citation: Nishat Afroz, Divya Rabindranath, Nida Shamim, Azka Anees Khan and Senthil, P., 2015. "Synchronous transitional cell carcinoma and renal cell carcinoma presenting with hydronephrosis: A rare case report", *International Journal of Current Research*, 7, (9), 20594-20596.

INTRODUCTION

Renal cell carcinoma (RCC) and urothelial carcinoma (UC) of the upper urinary tract are not uncommon urological malignancies, taken individually. Renal cell carcinoma is a well-known tumor, accounting for approximately 3 percent of adult malignancy and approximately 85 percent of all primary renal neoplasms; the tumors are usually adenocarcinomas. The second most common primary neoplasm is of the renal pelvis or ureter, accounting for 7 to 8 percent. The majority of these are transitional cell carcinomas. Their simultaneous occurrence in a patient is, however, extraordinarily rare. To our knowledge there are only 47 cases of synchronous renal adenocarcinoma and TCC reported in the literature. (Fernandez Arjona et al., 2005; Demir et al., 2004) Pre or intraoperative recognition is important so that ureteral resection is performed. We report a case of synchronous RCC and UC of the ipsilateral renal unit in a patient operated for unilateral hydronephrosis with pelviureteral junction (PUJ) calculus.

Case Report

The patient was a 65 year old male who presented with a history of pain in the right flank for the past 4 months along with sudden onset hematuria and increased frequency.

*Corresponding author: Divya Rabindranath, Department of Pathology, J.N. Medical College, Aligarh, India. His medical history included hypertension with medication for past 15 years along with laparoscopic cholecystectomy, and with no history of smoking or chemical exposure. He was hemodynamically stable and did not require bladder irrigation. Physical examination revealed a an irregular palpable mass in the right side of abdomen alongwith tenderness in the right angle. Lab tests revealed neutrophilic costovertebral leucocytosis with raised ESR, mild elevation in blood urea and serum creatinine levels along with normal serum electrolyte levels. X-ray KUB and Ultrasonography were suggestive of hydronephrotic right kidney with mutilple renal pelvic calculi and normal contralateral kidney (Fig.1). Intravenous pyelogram revealed right nephrolithiasis with no excretion of contrast suggesting a non-functional right kidney. Urine cytology revealed only epithelial cells and RBCs.

The patient was scheduled for laparoscopic right radical nephrectomy, Per-operative findings revealed a grossly hydronephrotic kidney with a large calulus in the renal pelvis along with a mass in the PUJ .Whole of the kidney was excised along with the mass. On gross examination, kidney measured $17 \times 6 \times 4$ cm with a greyish growth at the PUJ measuring $7.5 \times 5 \times 4$ cm having an outer shiny and bosselated surface. Another firm white globular mass measuring $4 \times 3 \times 1$ cm was identified near the middle part of right kidney (Fig.2). On microscopic examination, sections from different parts of multicystic kidney showed features of chronic pyelonephritis and presence of an

invasive carcinoma of transitional type (TCC grade II/III) with tiny foci of squamous metaplasia (Fig.3).

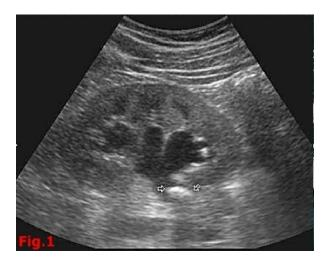

Fig.1. Ultrasonogram showing hydronephrotic right kidney with multiple renal calculi

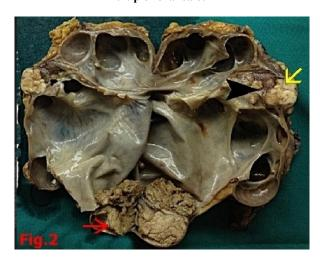

Fig. 2. Gross picture showing a globular mass at the PUJ (red arrow) and another small growth at the middle of right kidney (yellow arrow)

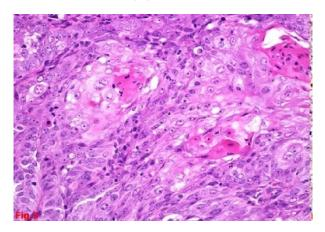

Fig. 3. Photomicrograph of PUJ mass showing invasive transitional cell carcinoma with squamous metaplasia (H&E x 200X)

There was also one focus in the renal capsular area of clear cell carcinoma (RCC) (Fig.4). Thereby, a diagnosis of synchronous multifocal transitional cell carcinoma with single focus of clear cell carcinoma with chronic pyelonephritis and nephrolithiasis was made with pathological stage pT3NxMx. The immediate post operative period of the patient was uneventful however, the patient was lost to follow up 1 month after surgery.

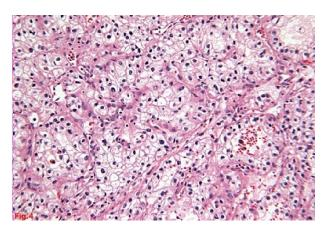

Fig. 4. Photomicrograph showing clear cell renal cell carcinoma of Furhmann's grade2. (H&E X 100X)

DISCUSSION

Renal cell carcinoma represents 3% of adult cancers, with 20% invading the collecting system or capsule. (Novick et al., 2002) Ten percent of renal tumours arise in the renal pelvis, of which 90% are UC.4 The documented occurrence of both of these types of tumours in the same kidney is extremely rare, with the literature limited to a few small series and case reports. In the English-language literature, the first report was by Graves and Templeton in 1921 and the most recent by Mucciardie and colleagues in 2015. (Graves and Templeton, 1921; Demir et al., 2004; Lee et al., 1994; Mucciardi et al., 2015) A Spanishlanguage review and case series reported 47 described cases, and suggested no worse prognosis associated with this dual pathology. (Fernandez Arjona et al., 2005) The authors' review suggested that there were no readily identifiable risk factors for the simultaneous occurrence of both tumours, although 24% of the patients were smokers. Ninety percent of patients presented with hematuria, 19% with flank pain and 14% with a palpable flank mass. Twenty-four percent of patients in this review had evidence of metastatic disease at presentation (in their case report, the patient presented with intracranial metastatic disease 3 months after nephroureterectomy).

The prognosis for a patient with dual malignancies is likely most influenced by the more aggressive of the 2 tumours. Our patient's RCC was pathologically a pT1 lesion with no evidence of metastatic disease. Our patient's UC was pathologically high grade and a pT3 lesion, with involvement of renal sinus fat via invasion through muscle. A renal pelvic location has improved survival in UC versus a ureteral primary, (Guinan *et al.*, 1975; Park *et al.*, 2004) though Holmang and Johansson (Holmang and Johansson, 2005) have suggested only 25% survival in high-grade pT3 upper tract UC. The UC was likely the more ominous primary lesion in this patient.

Hematuria is one of the classic findings of RCC but is usually a late symptom. Although CT scan would have likely found this lesion, it was declined by the patient in favour of expedited treatment. The treating surgeon agreed with this course of action as the clinical presentation and pre-operative findings were in favour of a non-neoplastic lesion. The patient had an uneventful in-hospital course, and was well at his first follow-up clinic visit after surgery. Further follow-up will combine aspects of recommended follow-up for both RCC and UC, as per published guidelines. (NCCN, 2008)

Conclusion

To summarise, one should be aware of the possibility of synchronous renal tumours, as they do rarely occur, including there coexistence with other non-neoplastic renal lesions and to request intraoperative pathology consultation in the setting of nephrectomy for unusual renal lesions. In this case, 2 cancers presented together as an incidental per-op finding in a surgically unrelated lesion, in an atypical manner, but their simultaneous presence was even more unexpected.

REFERENCES

- Demir, A., Onol, F.F., Bozkurt, S. and Turkeri, L. 2004. Synchronous ipsilateral conventional renal cell and transitional cell carcinoma. *Int. Urol. Nephrol.*, 36:499– 502.
- Demir, A., Onol, F.F., Bozkurt, S., *et al.* 2004. Synchronous ipsilateral conventional renal cell and transitional cell carcinoma. *Int. Urol. Nephrol.*, 36:499-502.
- Fernandez Arjona, M., Santos Arrontes, D., De Castro Barbosa, F. *et al.* 2005. Synchronic renal cell carcinoma and ipsilateral transitional cell carcinoma: case report and bibliographic review. Arch Esp Urol (Spain) 58:460–3.

- Fernandez Arjona, M., Santos Arrontes, D., De Castro Barbosa, F., *et al.* 2005. [Synchronous renal clear-cell carcinoma and ipsilateral transitional-cell carcinoma: case report and bibliographic review] [article in Spanish]. *Arch. Esp. Urol.*, 58:460-3.
- Graves, R.C. 1921. Templeton ER. Combined tumors of the kidney. *J. Urol.*, 5:517-37.
- Guinan, P., Vogelzang, N.J., Randazzo, R., *et al.* 1992. Renal pelvic cancer: a review of 611 patients treated in Illinois 1975–1985. *Urology*, 40:393-9.
- Holmang, S. and Johansson, S.L. 2005. Urothelial carcinoma of the upper urinary tract: comparison between the WHO/ISUP 1998 consensus classification and WHO 1999 classification system. *Urology*, 66:274-8.
- Lee, J.W., Kim, M.J., Song, J.H., *et al.* 1994. Ipsilateral synchronous renal cell carcinoma and transitional cell carcinoma. *J. Korean Med Sci.*, 9:466-70.
- Messing, E.M. 2002. Urothelial tumors of the urinary tract. In: Campbell M, Retik AB, Vaughan ED, editors. Campbell's urology. 8th ed. Philadelphia: Saunders; p.2732-84.
- Mucciardi, G., Galì, A., D'Amico, C., Muscarà, G., Barresi, V. and Magno, C. 2015. Transitional Cell Carcinoma of the Renal Pelvis With Synchronous Ipsilateral Papillary Renal Cell Carcinoma: Case Report and Review. *Urology Case Reports*, 3(4):93-95.
- National Comprehensive Cancer Network, 2006. NCCN Clinical Practice Guidelines in Oncology, Bladder Cancer, Including Upper Tract Tumors and Urothelial Carcinoma of the Prostate, 2006. Fort Washington (PA): The Network; 2008
- Novick, A.C. and Campbell, S.C. 2002. Renal tumors. In: Campbell M, Retik AB, Vaughan ED, editors. Campbell's urology. 8th ed. Philadelphia: Saunders; p. 2672-731.
- Park, S., Hong, B., Kim, C.S., *et al.* 2004. The impact of tumor location on prognosis of transitional cell carcinoma of the upper urinary tract. *J. Urol.*, 171:621-5.
