

Available online at http://www.journalcra.com

International Journal of Current Research Vol. 9, Issue, 01, pp.44915-44918, January, 2017 INTERNATIONAL JOURNAL OF CURRENT RESEARCH

RESEARCH ARTICLE

COMPARISION BETWEEN CONVENTIONAL ACID –FAST STAINING AND LEDS MICROSCOPY IN THE DIAGNOSIS OF PULMONARY AND EXTRA-PULMONARY TUBERCULOSIS

*Dr. Tejashree, A., Archana Hegde, M., Dr. Deepashree, R. and Ahmed Ali Khan

Department of Microbiology, JSS Medical College, Mysore

ARTICLE INFO	ABSTRACT			
Article History: Received 27 th October, 2016 Received in revised form 22 nd November, 2016 Accepted 20 th December, 2016 Published online 31 st January, 2017	Background: Tuberculosis (TB) continues to be one of the world's most important infectious causes of morbidity and mortility. The backbone of TB diagnosis worldwide continues to be smear microscopy. For microscopic detection of acid fast bacilli (AFB), fluorescence microscopy (FM using Auramine staining has been shown to have 10% higher sensitivity compared to routine ligh microscopy used with Ziehl-Neelsen (ZN) staining, without compromising specificity.			
	Objectives: This study is carried out to diagnosis of pulmonary and extra-pulmonary Tuberculosis by Fluorescence microscopy and comparing the smear sensitivity and specificity of conventional Light			
Key words:	microscopy with ZN (Gabbet's method) and FM with LED microscopes.			
Tuberculosis (TB), Fluorescence Microscopy (FM), Ziehl-Neelsen (ZN) staining, Light Emitting Diode (LED) microscopy.	 Materials and Methods: About 100 samples were included in the study. These samples belonged to suspected cases of pulmonary and extra-pulmonary Tuberculosis. Samples were stained both by Gabbet's and Fluorescent staining as per standard protocol. Results: Out of total 100 samples included in the study, 71 were sputum samples and 29 were of othe body fluids. Of all, 18 were found to be positive by both FM and ZN staining.25% (4/18)of th samples belong to female patients and 75%(14/18)were from male patients with an incidence rate of the study. 			
	who tested positive. Conclusion: Use of FM helped in rapid detection of tubercle bacilli from various body fluids when the organisms were scanty.			

Copyright©2017, *Tejashree et al.* This is an open access article distributed under the Creative Commons Attribution License, which permits unrestricted use, distribution, and reproduction in any medium, provided the original work is properly cited.

Citation: Dr. Tejashree, A., Archana Hegde, M., Dr. Deepashree, R. and Ahmed Ali Khan, 2017. "Comparision between conventional acid –Fast staining and LEDs microscopy IN the diagnosis of pulmonary and extra-pulmonary tuberculosis", *International Journal of Current Research*, 9, (01), 44915-44918.

INTRODUCTION

Tuberculosis (TB) continues to be one of the world's most important infectious causes of morbidity and mortility. An estimated 9.4 million people develop TB disease each year and approximately 1.7 million die from the disease. (WHO 2010) In 2011, out of the total 9 million cases of TB recorded worldwide 2.3 million were found in India with a 0.32 million mortality rate. (Revised National Tuberculosis Control Program, 2006) One of the key step in TB control is case detection. Although advances in diagnostics are leading to the introduction of new tests (Small and Pai, 2010), the backbone of TB diagnosis worldwide continues to be smear microscopy. Thus, increasing the sensitivity of smear microscopy could have a large impact on global TB case detection rates. (Steingart et al., 2006) For microscopic detection of acid fast bacilli (AFB), fluorescence microscopy (FM) using Auramine staining has been shown to have 10% higher sensitivity compared to routine light microscopy used with Ziehl-Neelsen (ZN) staining, without

*Corresponding author: Dr. Tejashree, A. Department of Microbiology, JSS Medical College, Mysore compromising specificity. (Steingart et al., 2006) FM is also more time efficient, with one large study reporting FM to take 25% of the time required for ZN examination. (Bennedsen and Larsen, 1996) Light emitting diode (LED) microscopy is a novel diagnostic tool developed primarily to allow resources poor parts of the world access to the benefits of FM. (Hanscheid, 2008) compared to conventional mercury vapor fluorescence microscopes are less expensive and have lower maintenance requirements. The diodes are very durable, do not require warm-up time, and do not contain toxic products. Importantly, they are reported to perform equally well without a darkroom. (Shenai et al., 2011) Many of the benefits of LED technology would also be appealing to laboratories in highincome countries if LED microscopy is equivalent in performance to conventional FM. Indeed, the World Health Organization (WHO) recently recommended that conventional FM be replaced by LED-FM in all settings where fluorescence microscopy is currently used, and that LED-FM in all settings where fluorescence microscopy is currently use, and that LED FM be phased in as an alternative to conventional ZN microscopy in all settings. (WHO, 2010) This study is carried out for diagnosis of pulmonary and extra-pulmonary

Tuberculosis by Fluorescence microscopy and comparing the smear sensitivity and specificity of conventional Light microscopy with ZN (Gabbet's method) and FM with LED microscopes.

MATERIALS AND METHODS

About 100 samples were included in the study for a period of 2 months. These samples belonged to suspected cases of pulmonary and extra-pulmonary Tuberculosis. Samples included sputum, broncho-alveolar lavage(BAL) fluid, Bronchial wash (BW) and various body fluids like CSF, Ascitic fluid, Pleural fluid, Synovial fluid, which were processed as per the standard protocol. Samples were stained both by Gabbet's and Fluorescent stain.

Gabbet's staining method: Flood the smear with concentrated carbolfuschin for 10mins. Wash with water. Flood with Gabbet's methylene blue for 3mins. Wash with water. Air dry the smear and examine under oil immersion objective by light microscopy.

Fluorescence staining method: Heat fixed smears were flooded with Auramine O (AO) for 15minutes, then rinsed with sterile water; decolorize with acid-alcohol for 2 minutes, then rinsed with sterile water; counter stained with potassium permanganate for 2-4 minutes, then rinsed with sterile water and allowed to air dry and examine with LED microscope.

OBSERVATION AND RESULTS

Out of total 100 samples included in the study, 71 were sputum samples and 29 were of other body fluids such as Ascitic fluid-8, Pleural fluid-5, CSF-13, Urine-1, and ET-2.

Of all the 100 samples 18 were found to be positive by both FM and ZN staining, that is, 18% of the samples were positive for tubercle bacilli. All the 18 samples were positive for tubercle bacilli were of sputum and none of the other body fluids were positive. 25% of the samples belong to female patients with an incidence rate of 4 out of 18 who tested positive. 75% of the suspected cases were male patients with an incidence rate of 18 who tested positive.

Table 1. Results of ZN w/ LM and FM w/LED in various samples collected

Sample Type	Total no. of samples	ZN w/ LM Positive	ZN w/ LM Negative	FM w/ LED Positive	FM w/ LED Negative
Sputum	71	18	53	18	53
Ascitic fluid	8	0	8	0	8
Pleural fluid	5	0	5	0	5
CSF	13	0	13	0	13
Urine	1	0	1	0	1
ET	2	0	2	0	2
Total	100	18	82	18	82

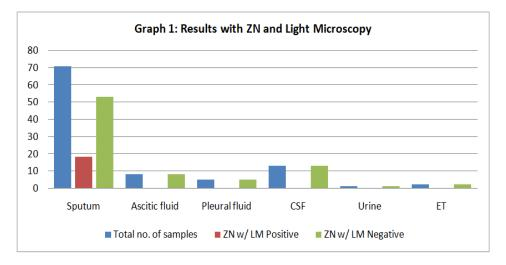

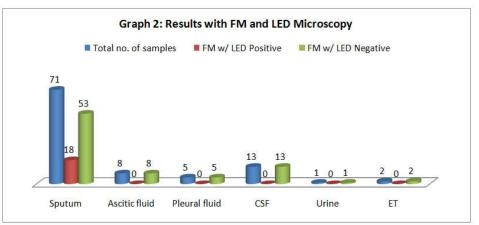

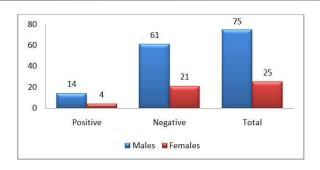

Graph 3. Sex wise distribution

DISCUSSION

The operational benefits of LED microscopes over conventional light microscopes would certainly be of interest for laboratories of high-income as well as low and middle income settings. Working without the need for a dark room using LED microscopes could significantly improve workflow and maximize space utilization in the lab. However, these benefits would not be sufficient to adopt LED FM in highincome settings unless the sensitivity and reading efficiency associated with conventional LM ZN were maintained with LED FM. In this LED evaluation, we found no difference in diagnostic accuracy. When smears were stratified by their specimen type, their diagnostic accuracy remained equivalent. The analysis was also performed by specimen and not by patient. While this is consistent with most other studies in this field, we recognize that the lack of independence between specimens arising from the same patient may overestimate the precision of accuracy estimates. ZN stain can detect bacilli when they are in the order of 10^{5} /ml of the sputum, where as a more sensitive AO stain can detect in the order of 10^4 /ml of sputum. In the present study, out of the 100 samples examined, 18% cases were detected by ZN and FM staining methods respectively. Almost similar results have also been reported by studies done by SarojGolia et al. (10.57% and 16.56% were positive by ZN and AO staining) 2013 (SarojGolia et al., 2013), and Suriakumar et al, 2012 (Prasanthi et al., 2005). Whereas higher smear positivity rates were shown by Prasanthi et al, 2005(50% by ZN, 69% by AO) (Suria Kumar et al., 2012) and Ulukanligil et al (67.6% by ZN, 85.2% by AO) (Desai et al., 2009). In the present study, out of the 100 samples examined, none of the cases detected AFB in body fluids by both ZN and FM staining methods respectively. But results have been reported by studies done by K. Desai et al (out of 28 extra-pulmonary samples 6(21.42%) were positive by FL stain and 4(14.28%) were positive by ZN staining (Desai et al., 2009). These results show FL staining technique is more sensitive in detection of AFB in sputum as well as extra-pulmonary samples as compared to ZN stain. Similar results were obtained by Githuri et al (80%by fluorescent microscopy and 65% by ZN staining) (Githui et al., 1993), Ulukanligil et al also obtained 85.2% positivity by fluorescent microscopy and 67.6% by ZN method. (Ulukanligil et al., 2000) Similar results obtained by S J Murray et al (93%by FL microscopy and 73% by ZN method) (Murray et al., 2003), K. Prashanthi et al. (69%by FL microscopy and 50% by ZN method) (Suria Kumar et al., 2012) and Jain et al. (41%by FL microscopy and 32%by ZN method) (Jain et al., 2002).

Conclusion

After conducting this study we can conclude that fluorescence microscopy with LED microscopes has various diagnostic advantages over conventional ZN staining. Increased sensitivity of fluorescence microscopy allows more time efficient screening of sputum and other body fluids. This is highly advantageous, particularly when high numbers of samples are to be screened per day, because the majority of laboratory time is spent confirming negative smear results. Use of FM helped in rapid detection of tubercle bacilli from various body fluids when the organisms were scanty. This was possible as the tubercle bacilli stood out as bright objects against a dark background in fluorescence microscopy which made them easily identifiable hence causing less eye-strain. In simple words the bacilli "looked at us" instead of we trying to look for them. Although these advantages are more apparent in practice, a larger sample load needs to be assessed before we can come to more narrowed down conclusion.

REFERENCES

- Ba. F. and Rieder H.L 1999. A comparison of fluorescence microscopy with the Ziehl-Neelsen technique in the examination of sputum for acid-fast bacilli. *Int J Tuberc Lung Dis.*, 3(12):1101–1105.
- Bennedsen J, Larsen SO1996. Examination for tubercle bacilli by Fluorescence microscopy. *Scand L. Respir Dis.*, 47: 114-120. doi: 10.1017/S0953756202006676.
- Desai, K., S. Malek, C. Mehtaliya. Comparative study of ZN Staining v/s fluorochrome stain from Pulmonary and extra pulmonary Tuberculosis. GMJ/August-09 Vol.64 No.2.
- Dr. J. Suria Kumar. Dr. C. Chandrasekar. Dr. S. Rajasekaran. Comparison of conventional and fluorescent staining methods in diagnosis of pulmonary tuberculosis among HIV seropositive individuals. *Jr of Evolution of Med and Dental Sci.*, 2012; Vol1, Issue4:463-466.
- Githui W, Kitui F, Juma ES, Obwana DO, Mwai J, Kwamasga D.A 1993. Comparative study on the reliability of the flurescence microscopy and Ziehl-Neelsen method in the diagnosis of pulmonary tuberculosis. *East Afr Med J.*, 70:263-6.
- Hanscheid, T. 2008. The future look bright: low cost Fluorescent microscopes for detection of Mycobacterium tuberculosis and Coccidiae. *Trans R Soc Trop Med Hyg.*, 102: 520-521. doi: 10.1016/j.trstmh.2008.02.020.
- Jain, A., A Bhargawa, SK Agarwal. 2002. A Comparative study of two commonly used staining techniques for acid fast bacilli in clinical specimens. *Ind. J. Tub.*, 49;161.
- Murray, S J., A Barrett, JG Magee, R Freeman. 2003. Optimisation of acid fast smears for the direct detection of mycobacteria in clinical samples. J. Clin.Pathol., 56;613-615.
- Prasanthi K. and Kumari AR. 2005. Efficacy of fluorochrome stain in the diagnosis of pulmonary tuberculosis co-infected with HIV. *Indian J Med Microbiol.*, 23:179–81.
- Revised National Tuberculosis Control Program, Government of India.
- SarojGolia, VivekHittinahalli, Nirmala A.R, Sangeetha K.T, Asha S Kamath B. 2013. A comparative study of auramine staining using led Fluorescent microscopy with ziehlneelsen staining in the diagnosis of pulmonary tuberculosis. Journal of Evolution of Medical and Dental Sciences/ Volume 2/ Issue 20/ May 20, Page 3450-3456.
- Shenai S, Minion J, Vadwai V, Tipnis T, Shetty S, et al. 2011. Evaluation of light emitting diode-based Fluorescence microscopy for the detection of mycobacteria in a tuberculosis-endemic region. Int J Tuberc Lung Dis., 15: 483-488. doi: 10.5588/ijtld.10.0229.

- Small PM. and Pai M 2010. Tuberculosis diagnosis-time for a game change. N Engl J Med., 363:1071.doi:10.1056/ NEJMe1008496.
- Steingart KR, Henry M, Ng V, Hopewell PC, Ramsay A, et al. 2006. Fluorescence versus conventional sputum smear microscopy for tuberculosis: a systemic review. Lancet Infect Dis., 570-581. doi: 10.1016/S1473-3099(06) 70578-3.
- Steingart KR, Ng V, Henry M, Hopewell PC, Ramsay A. et al. 2006. Sputum processing methods to improve the sensitivity of smear microscopy for tuberculosis: a systematic review. *Lancet Infect Dis.*, 6:664-674. doi: 10.1016/S1473-3099(06)70602-8.
- Ulukanligil M, Aslan G, Tasci S. 2000. A comparative study on the different staining methods and number of specimens for the detection of acid-fast bacilli. *MemInstOswaldo Cruz.*, 95:855-8.
- World Health Organization 2010. Fluorescent light emitting diode(LED) microscopy for diagnosis of tuber culosis: policy statement. http://wwwwhoint/tb/dots/laboratory/ whopolicy led microscopy july10pdf.
- World Health Organization 2010. Global Tuberculosis Control. Geneva, Switzerland.
