

Available online at http://www.journalcra.com

International Journal of Current Research Vol. 9, Issue, 07, pp.54334-54336, July, 2017 INTERNATIONAL JOURNAL OF CURRENT RESEARCH

RESEARCH ARTICLE

HEAVY INFESTATION OF PHOENICOLEPSIS NAKURENSIS IN A FLAMINGO (PHOENICOPTERUS RUBER) IN VAN

*1Serkan YILDIRIM, ²Cumali OZKAN, ³Ozlem ORUNC KILINC, ²Pınar TANRITANIR EKICI, ⁴Mustafa OZBEK and ⁵Omer Faruk KELES

¹Ataturk University, Faculty of Veterinary Medicine, Department of Pathology ²Yuzuncu Yil University, Faculty of Veterinary Medicine, Department of Internal Medicine ³Yuzuncu Yil University, Ozalp Vocational School ⁴Yuzuncu Yil University, Vocational School of Health ⁵Yuzuncu Yil University, Faculty of Veterinary Medicine, Department of Pathology

ARTICLE INFO	ABSTRACT
Article History: Received 13 rd April, 2017 Received in revised form 11 th May, 2017 Accepted 16 th June, 2017 Published online 31 st July, 2017	The material of this study was consisted of a major flamingo brought to the animal hospital on June, 2013 with complaints of weakness, anorexia and diarrhoea. During the clinical examination, animal died and later autopsy was performed. Macroscopically; sanguineous exudates in abdominal cavity, hyperaemic intestinal serosa with thickened and smooth loops were observed. In the epithelium, erosions and ulcerations were observed. In addition to these macroscopical findings, adult parasites were observed in the intestinal lumen. After autopsy, tissue samples were acquired in 10% formalin solution and intestinal content were sent to laboratory for histopathological examination. Hyperaemia on the intestinal serosa and enteritis characterized with oedema and haemorrhage were determined according to the histopathological examination. Villous atrophy in the intestinal epithelium was determined as a result of necrosis, erosion and ulceration. After parasitological examination, adult form and eggs of <i>Phoenicolepsis nakurensis</i> were observed. As this is the first case reported in our country and this parasite may be an important reason for death caused by enteritis in flamingos; it is concluded that taking this parasite into consideration will be beneficial.
Key words:	
Flamingo, Lake Erçek, <i>Phoenicolepis nakurensis</i> , Histopathology, Turkey.	

Copyright©2017, Serkan YILDIRIM et al. This is an open access article distributed under the Creative Commons Attribution License, which permits unrestricted use, distribution, and reproduction in any medium, provided the original work is properly cited.

Citation: Serkan YILDIRIM, Cumali OZKAN, Ozlem ORUNC KILINC, Pinar TANRITANIR EKINCI, Mustafa OZBEK and Omer Faruk KELES. 2017. "Heavy infestation of phoenicolepsis nakurensis in a flamingo (phoenicopterus ruber) in van", *International Journal of Current Research*, 9, (07), 54334-54336.

INTRODUCTION

Migratory birds such as flamingos use a variety of regions as migratory route. One of these routes include Lake Ercekin Van. Lake Ercek hosts thousands of these kinds of birds during their migration to Africa. Every year, approximately 3000 flamingos visit the lake and stay there between June and August. Lake Erçek is located at 20 km east of Lake Van in 38° 28' N 43° 20' E coordinates. It is an important bird area according to national and international marshy grouping and accepted as group B marshy region (Kear, 1985; Adizel and Durmus, 2009). Endoparasites are common in wild birds but rarely cause death. However, when animals are infected with another pathogens or become stressed, parasites may become more problematic and cause death (La Sala and Martorelli, 2007). Despite a paucity of studies regarding the effects of helminth infection on sea birds, it is suggested to research the serious effects of helminths (Woog et al., 2011).

*Corresponding author: Serkan YILDIRIM,

Yuzuncu Yil University, Faculty of Veterinary Medicine, Department of Pathology

Phoenicolepis nakurensis is a cestode belong to Hymenolepididae family and mostly found in Anseriformes and Phoenicopteriformes birds. These cestodes have a scolex with four large rounds or oval unarmed suckers, retractile rostellum with a single crown of eight skrjabinoid hooks with rudimentary guard and slightly curved two pairs of longitudinal excretory vessels ventral to the genital ducts and few testes.

There is not any distinct neck. In all proglottides, width is longer than length except the last gravid proglottides which are longer than the width (Jones and Khalil, 1980). The adult forms are especially present in the intestines and lead to several symptoms. However there are not sufficient studies performed on helminth infections on flamingos. The importance of this case is its being the first reported *P.nakurensis* case in flamingos, evaluating the histopathological findings in detail and pointing out that this parasite may be an important reason for enteritis in flamingos and may lead to death.

CASE REPORT

The material of this study was consisted of a major flamingo brought to the animal hospital on June, 2013 with complaints of weakness, anorexia and diarrhoea. During the clinical examination, animal died and later sent to pathology laboratory in order to perform autopsy. Tissue samples obtained for histopathological examination were fixed in 10% buffered formalin, embedded in paraffin blocks and cut into 4µm sections. Sections are stained with hematoxylin and eosin and examined microscopically. For parasitological examination, intestinal content and tissue were sent to parasitology laboratory inside 70% alcohol. In the laboratory, at first whole gastrointestinal tracts were examined macroscopically. Abdominal cavity was filled with sanguineous exudates. When small intestines were examined, numerous hymenolepid cestodes were found together with haemorrhagic enteritis. There were erosions and ulcers in the intestinal surface where parasites firmly attached.

Later on, a number of 35 parasites were collected from the intestinal content and sent to laboratory for parasitological classification. Adult form and gravid strobila of Phoenicolepsis naukrensis are given on Fig. 1-A. Parasite eggs are given on Fig. 1-B. According to the classification; these cestodes were belong to the Hymenolepididae because of having a scolex with four suckers and a single crown of rostellar hooks. P. *nakurensis* is characterized by the size and shape of the hooks, scolex and strobila (Figs. 1-C,D). Measurements of certain morphological properties of *P. nakurensis* can be found in this study: Length 2.0 - 2.5mm, width 0.101 - 0.120 mm, scolex 104 - 110 μm x 147 - 152 μm, rostellum 231-240 μm x 35-38 μm, suckers 73-75 μm x 102-103 μm, rostellar sac (180-195 μm x40-55 μm) extending into the first few segments behind the scolex. There is not any distinct neck. Rostellar hooks skrjabinoid 95-100 µm long with a rudimentary guard and curved blade (Figs. 1-C,D).

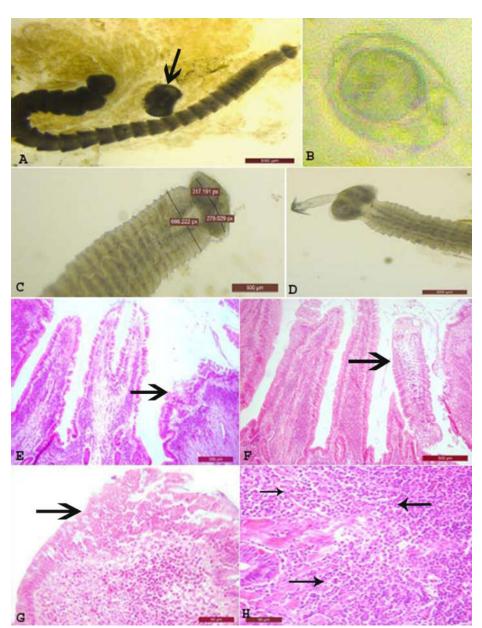

Figure 1. A. Mature parasite and last gravid strobila (arrow). B- Eggs spindle shaped C-D- Appearence of scolex and rostellum.
 E-necrosis and eresion in intestinal epithelium. E,G- Partial villous atrophy in intestinal epithelium due to necrosis, eresion and ulseration(arrow) Bar: 50µm.
 F- Parasite hold firmly to the intestinal epithelium (arrow), Bar: 50µm.
 H- Numerous lymphoplasmacytic cells infiltration, eosinophils and erythrocytes in inflamation area (arrows), H&E, Bar: 50µm

All proglottides are wider than length except last gravid proglottides which are longer than width. Eggs have spindle shapewith the size of 17-19x7-9 µm (Fig. 1-B). After the parasitological examination, the parasites are specified as P.nakurensis (Jones and Khalil, 1980). P. Nakurensisin thea major flamingo detected in this study was the first case recorded in Turkey. In histopathologic examination. oedematous haemorrhagic enteritis, thickening and hyperemia observed in intestinal serosa. Partial atrophy in intestinal villi was formed depending on necrosis, ulceration and erosion of intestinal epithelia (Figs. 1-E,G). In the examination of histopathological sections, parasites were observed to be firmly attached to small intestines. Cestodes deeply embedded at the base of the crypts between intestinal villi (Fig. 1-F). Parasites attached to the intestinal epithelium were often surrounded by mixed inflammatory infiltrates consisting of lymphoplasmacytic cells and erythrocytes (Fig. 1-H).

DISCUSSION

According to various studies, endoparasites in wild birds were reported frequently and may cause death (Shaw and Kocan, 1980; Farias and Canaris, 1986; Poynton et al., 2000; La Sala and Martorelli, 2007). There are limited studies on histopathological effects of intestinal helminths in wild birds. Therefore, it is thought important to report the case and present the histopathological findings. La Sala and Martorelli (2007) identified that severe lesions and obstruction caused by Profilicollis chasmagnathi in Olrog's gulls. In a Houbana bustard infected with acanthocephalan Mediarhynchus taeniatus and the cestodes Otiditaenia conoideis and Hispuniolepis falsata, damages in mucosa of the large intestine were observed (Jones et al., 1996). Histological studies made by Bahrami et al. (2012) showed a visible vascular congestion and a massive lymphoplasmacytic infiltration inside the smooth muscular layer of the small intestine of infected pigeons with various helminths. In the current case, intestinal lesions caused by heavy Phoenicolepsis nakurensis infestation and histological findings were determined. These findings were found similar to the findings mentioned above. The parasite fauna of flamingos (Phoenicopterus spp.) is poorly known. Cestodes of the genus Amabilia, Cladogynia, Sobolevicanthus and Gynandrotaenia were found incidentally in free-ranging flamingos in Yucatan, Mexico (Aguirre et al., 1991). Cladogyniaspp. and Leptotaenia inischnorhyncha were found in flamingos in Greece (Papazahariadou et al., 2008). Jones and Khalil (1980) reported from Lake Nakuru, Kenya. Gynandrotaenia stammeri, Cladogynia phoeniconaiadis, Flamingolepis tengizi, F. dolguschini, P. nakurensis and Striatofilaria phoenicopteri species in lesser flamingo. Threlfall (1981) was detected Echinostoma revolutum, Orchipedum sp., Tetrameres coccinea, Polymorphus obtusus, ischnorhyncha, Hymenosphenacanthus Leptotaenia cirrostylifera, Flamingolepis sp.species and also one unidentified species from Hymenolepididae family in American flamingos. This the first P.nakurensis case in our country seen in flamingos living in Lake Erçek. Jones and Khalil (1980) report that Flamingolepis species are most common Hymenolepid cestodes in flamingos. P. nakurensis belongs to Hymenolepididae family, however it is distinguished from Flamingolepis genus by sucker and hook characters of rostellum and also with spesific structure of their strobila.

In *F. tengizi* fine hairs are present on rostellum and in *F. dolguschini* a distinctive neck is present and its strobila structures are different from *P. nakurensis*. Properties of parasite identified in the current study are given in Figure 1.

Conclusion

As a result; Lake Erçek in Van is an important migration centre for flamingos and as this is the first case report regarding the flamingos in this region; its concluded that this parasite should be taken into consideration because of enteritis and death in flamingos.

REFERENCES

- Adızel, Ö. and Durmuş, A. 2009. A study on bird species under threat and avifauna of Erçek Lake (Van-Turkey). Scientific Research and Essay 4 (10):1006-1011.
- Aguirre, A.A., Cook, R.S., McLean, R.G., Quan, T.J. and Spraker, T.R. 1991. Occurrence of potential pathogens in wild Caribbean flamingos (Phoenicopterus ruber ruber) during a lead poisoning die off in Yucatan, Mexico. Journal of Zoo and Wildlife Medicine 22:470–475.
- Bahrami, A.M., Doosti, A., Nahrevanian, H. and Shamsi. M. 2012. Pathological Study on Parasitism in Racing Pigeons;
 An Indication of Its Effects on Community Health. Advances in Environmental Biology 6(2):726-732
- Farias, D.J. and Canaris, A.G. 1986. Gastrointestinal Helminths of the Mexican Duck, Anas Platyrhnchos Diazi Rıdgway, from North central Mexico and Southwestern United States. Journal of Wildlife diseases 22(1):51-54.
- Jones A., Bailey, T.A., Nicholls, P.K., Samour, J.H. andNaldo. J.1996. Cestode and acanthocephala infections in captive bustards: New host and location records, with data on pathology, control and preventive medicine. Jornal of Zoo and Wildlife Medicine 27(2):201-208.
- Jones, A. and Khalil, L.F.1980. The helminth parasites of the lesser flamingo, Phoeniconaias minor (Geoffroy), from lake Nakuru, Kenya, Including a new cestode, Phoenicolepis nakurensis. Systematic Parasitology 2:61-76.
- Kear, J. 1985. Flamingo. In Campbell, B and Lack E.(Eds.) A Dictionary of Birds. T. & A.D. Poyser. Calton; pp, 217-218.
- La Sala, F.L. and Martorelli, S.R. 2007. Intestinal Acanthocephaladiosis in Olrog's Gull (Larus atlanticus): Profilicollis chasmagnathi as possible cause of death. Journal of Wildlife diseases 43(2): 269-273.
- Papazahariadoua, M., Diakoua, A., Papadopoulosa, E., Georgopouloub, I., Komnenou, A. and Sotiriadoua, K. A. 2008. Parasites of the digestive tract in free-ranging birds in Greece. Journal of Natural History 42 (5-8):381–398.
- Poynton, S.L., Mukherjee, G. and Strandberg, J.D. 2000. Cestodiasis with intestinal diverticulosis in lesser flamingo (Phoeniconaias minor). J Zoo Wildlife Med 31: 96-99.
- Shaw, G.M. and Kocan, A.A. 1980. Helminth fauna of waterfowl in Central Oklahoma. Journal of Wildlife diseases 16(1): 59-64.
- Threlfall, W. 1981. Helminth parasites of an American Flamingo from Newfoundland, Canada. Prog. Helminthol. Soc. Wash 48(1):89-90.
- Woog, F., Maierhofer, J. and Haag, H. 2011. Endoparasites in the annual cycle of feral Greylag Geese Anser anser. Wildfowl 61: 166-181.