

Available online at http://www.journalcra.com

International Journal of Current Research Vol. 10, Issue, 04, pp.67841-67843, April, 2018 INTERNATIONAL JOURNAL OF CURRENT RESEARCH

CASE REPORT

A RARE CASE OF IRRITATION FIBROMA IN A 10 YEAR OLD CHILD – DIAGNOSIS AND TREATMENT

¹Dr. Nithi N. Rajadhyaksha and ^{2,*}Dr. Shilpa S. Naik

¹D Y Patil University School of Dentistry, Nerul, Navi-Mumbai, India ²Department of Pedodontics and Preventive Dentistry, D Y Patil University School of Dentistry, Navi-Mumbai,

India

ARTICLE INFO	ABSTRACT
<i>Article History:</i> Received 10 th January, 2018 Received in revised form 26 th February, 2018 Accepted 09 th March, 2018 Published online 30 th April, 2018	In general gingival overgrowths are one of the most frequently encountered lesions in the oral cavity. These are caused by various etiological factors and every lesion displays a characteristic set of features. Irritation fibroma is a common benign exophytic oral lesion that develops secondary to tissue injury and is among the most common benign reactive lesions. It is extremely rare during the 1st decade of life. The present article reports a rare case of an Irritation fibroma present on the buccal aspect of the gingiva in lower anterior region in a 10 year old boy which was removed with a diode
Key words:	laser. The case was followed up with thorough scaling and oral hygiene maintenance instructions to eliminate the cause of reoccurrence.
Irritation fibroma, diode laser,	

Copyright © 2018, Nithi N. Rajadhyaksha and Shilpa S. Naik. This is an open access article distributed under the Creative Commons Attribution License, which permits unrestricted use, distribution, and reproduction in any medium, provided the original work is properly cited.

Citation: Dr. Nithi N. Rajadhyaksha and Dr. Shilpa S. Naik, 2018. "A rare case of irritation fibroma in a 10 year old child – diagnosis and treatment", International Journal of Current Research, 10, (04), 67841-67843.

INTRODUCTION

Excisional biopsy, children.

The oral cavity is a dynamic region that is constantly exposed to various external and internal stimuli, resulting in a myriad of diseases, from developmental to reactive and neoplastic. There are several oral soft tissue lesions in paediatric patients with different clinical presentations (Shafer et al., 2007 and Farista et al., 2015). In general gingival overgrowths are one of the most commonly and frequently encountered soft tissue lesions during clinical examination (Pai et al., 2014). The aetiology and pathogenesis of gingival lesions are still not well established. Most of these lesions are as a result of trauma or chronic irritation (Ghadimi et al., 2015). Fibroma of the oral mucosa is the most common benign neoplasm of the oral cavity which resembles growth and is derived from fibrous connective tissues. A fibroma is an inflammatory hyperplastic lesion of the connective tissue which results due to hyperplasia of constituent cells. A fibroma of the oral mucosa is most commonly seen in older adults but can occur at any age, with a prevalence of 1-2%. In children, it usually occurs due to chronic irritation from sources such as lip/cheek biting, pencil/ nail biting, overhanging restorations, poor oral hygiene (calculus), sharp tooth edges, or other oral prosthesis (Thakur et al., 2016 and Mishra and Pandey, 2016).

Recurrence rate is low but may be caused by repetitive trauma at the same site. Clinically, fibroma represents as an asymptomatic lesion that is either sessile or occasionally pedunculated; the affected site can be firm and resilient or soft with a spongy consistency. Colour is usually similar to the oral mucosa (Valério *et al.*, 2013). Several therapeutic procedures have been described in literatures for management of fibroma of which Diode laser has been recommended because of it's with various advantages (Kohli *et al.*, 2016). The present case report describes a rare case of an Irritation fibroma present on the buccal aspect of the gingiva in lower anterior region in a 10 year old boy which was treated by removal of the lesion with a diode laser, followed by thorough scaling and oral hygiene maintenance instructions.

Case report

A 10 year old boy reported to the Department of Pedodontics and Preventive Dentistry, with a chief complaint of a soft gingival overgrowth in lower front teeth region since 6 months. As per the history given by the parent a similar lesion was noted at the same place one year back which was surgically excided with a scalpel in a private clinic. No follow up protocol was then maintained. A detailed medical history was taken but no relevant medical issue or allergies were noted. On extra oral examination no asymmetry or deformity was noted with respect to the facial profile. Clinical examination showed

no lymph node enlargement. On intraoral examination, the lesion appeared to be a whitish, oval shaped, painless, well defined and pedunculated gingival overgrowth (Figure 1). The overgrowth had a firm consistency was smooth and shiny in appearance. The border of the overgrowth near the gingival attachment was slightly reddish than normal mucosa. It measured about 1.7×2.2 cm in diameter. Laboratory investigations were performed which revealed no systemic condition. An intraoral periapical radiograph was taken which showed no associated bone changes (Figure 2). The line of treatment was explained to the parents, and an informed consent was obtained before the surgical procedure. A conservative surgical excision with diode laser was carried out, under local anaesthesia. The procedure was done in contact mode. Surgical assistant grasped the gingival growth with tweezer and retracted with minimum tension. The fiberoptic tip was placed at the periphery and gradually moving around the lesion, continuously firing the laser to dissect out the fibroma completely (Figure 3a and 3b). The excised tissue was immersed in a 10% formalin solution and sent for histopathological examination. Antibiotics were not prescribed. Patient was instructed to apply Evion[®]400 thrice daily for 5 days. Patient was given strict oral hygiene instructions to maintain oral hygiene. Patient was recalled after 1 week to evaluate the healing which was uneventful. Recurrence was not reported on 12 months follow-up (Figure 4a and 4b).

Histopathology

The biopsy of the soft tissue was done and microscopic features were found which showed H an E stained section with parakeratinized stratified squamous epithelium, underlying connective tissue stroma shows numerous chronic inflammatory cells and blood vessels (Figure 5).

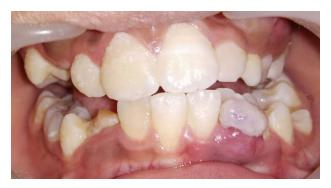

Figure 1. Gingival overgrowth

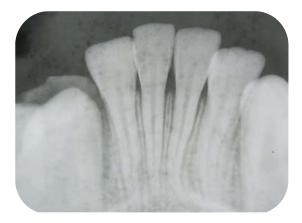

Figure 2. Periapical radiograph showing no associated bone changes

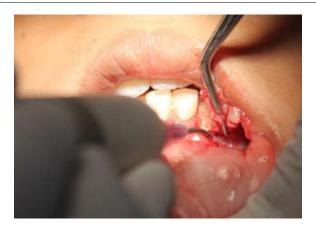

Figure 3a. Surgical excision with laser

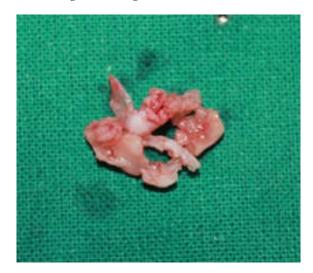

Figure 3b. Excised soft tissue

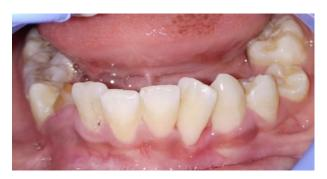

Figure 4a. 1 week follow up

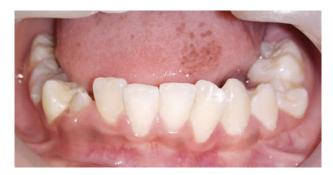

Figure 4b. 12 months follow up

DISCUSSION

Traumatic fibroma is a local reactive growth and proliferation of mucosa of the oral cavity in retort to injury or irritation. It occurs as a result of a chronic repair process that includes granulation tissue and scar formation resulting in a submucosal

fibrous mass (Bhayade et al., 2015). In the above discussed case, the patient presented with typical clinical features of irritation fibroma resulting from inability to maintain adequate oral hygiene due to malaligned lower incisors. Both clinical and histological features lead to final diagnosis of irritation fibroma. Recurrence of irritation fibroma is rare or uncommon. It may reoccur if the source of irritation or trauma is not removed. The best line of treatment is conservative surgical excision of the fibrous mass followed by management of source of irritation (Thakur et al., 2016, Mishra and Pandey, 2016 and Bhayade et al., 2015). In our present case report, surgical excision with diode laser was chosen as a treatment modality, over the conventional scalpel surgery. Laser surgery is superior to scalpel surgery for several advantages, including the need of small amount of local anesthetic agents, better cutting precision with laser than with the scalpel, a clearly visible cut and a more rapid haemostasis, because the lasers plugs the lymphatic and blood vessels, low risk of postoperative infections because the laser beam sterilizes the tissue simultaneously with cutting and minimal post-operative pain and swelling, which leads to faster post-operative healing and decreased scar formation (Kohli et al., 2016, Funde et al., 2015 and Nazemisalman et al., 2015). Moreover laser technology provides optimal care and can increase the cooperation of pediatric patients. The patient in the present case reported with good prognosis and an uneventful post-operative recovery and was advised to maintain oral hygiene thoroughly.

Conclusion

Soft tissue lesions should be diagnosed clinically and histopathologically to arrive at definitive diagnosis, as such lesions can be seen at variable sites. The Irritation Fibroma being asymptomatic is not a matter of concern to the patient till it grows in size or it interferes in normal function. So it is very important to rule out the lesion and its cause, to improve the prognosis and reduce the recurrence by planning definitive treatment. This case evaluates the clinical effectiveness for incorporating lasers as a regular tool in pediatric dental practice as it is a relatively simple and safe procedure.

REFERENCES

- Bhayade, S., Chandak, S., Bhondey, A., Atulkar, M., Sawarkar, P. and Traumatic Fibroma, 2015. A Rare Soft Tissue Entity in a Paediatric Patient. *Int J Oral Health Med Res.*, 2(4):52-54.
- Farista, *et al.*, 2015. Laser assisted excision of a gingival polyp in a pediatric patient: report of a case. *EJBPS.*, 2(4):600-607.
- Funde, S., Baburaj, MD. and Pimpale, SK. 2015. Comparison between Laser, Electrocautery and Scalpel in the Treatment of Drug-Induced Gingival Overgrowth: A Case Report. *IJSS Case Reports and Reviews*, 1(10):27-30.
- Kohli, A., Gupta, K., Pandey, M. and Dwivedi, A. 2016. Excision of Irritation Fibroma Using a Diode Laser. *Rama Univ J Dent Sci.*, Sep;3(3):26-29.
- Mishra, A. and Pandey, RK. 2016. Fibro-epithelial polyps in children: A report of two cases with a literature review. *Intractable Rare Dis Res.*, May;5(2):129-132.
- Nazemisalman, B., Farsadeghi, M. and Sokhansanj, M. 2015. Types of lasers and their applications in pediatric dentistry: a review. *J Lasers Med Sci.*, 6(3):96-101.
- Nikitakis, NG., Emmanouil, D., Maroulakos, MP. and Angelopoulou, MV. 2013. Giant Cell Fibroma in Children: Report of Two Cases and Literature Review. J Oral Maxillofac Res., 4(1):1-7.
- Pai, JB., Padma, R., Divya, Malagi, S., Kamath, V., Shridhar, A., et al., 2014. Excision of fibroma with diode laser: A case series. J Dent Lasers., 8:34-8.
- Sara Ghadimi, Nasim Chiniforush, Mahsa Najafi and Sepideh Amiri, 2015. Excision of Epulis Granulomatosa with Diode Laser in 8 Years Old Boy: A Case Report. J Lasers Med Sci., 6(2):92-5.
- Shafer and Hine, 2007. Levy Benign and malignant tumors of oral cavity. In: Shafer's Textbook of Oral Pathology (Rajendran R., Shivapathasundaram B., editors. eds). Elsevier, New Delhi, India, pp. 178-180.
- Thakur, *et al.*, 2016. Irritation Fibroma of Lower Lip in 9 Years Old Child- A Rare Case Presentation. IOSR-JDMS 15(12):89-92.
- Valério, R A., et al., 2013. Mucocele and Fibroma: Treatment and Clinical Features for Differential Diagnosis. Brazilian Dental Journal, 24(5):537-541.
