



International Journal of Current Research Vol. 11, Issue, 09, pp.6925-6929, September, 2019

DOI: https://doi.org/10.24941/ijcr.36530.09.2019

RESEARCH ARTICLE

KNOWLEDGE AND ATTITUDE REGARDING EMERGENCY MANAGEMENT OF TOOTH AVULSION AMONG MEDICAL INTERNS AND DENTAL INTERNS

*Dr. Deepak Jha, Dr. Anuradha Pathak and Dr. Haridarshan Singh Sidhu

Govt. Dental College and Hospital, Patiala, India

ARTICLE INFO

Article History:

Received 19th June, 2019 Received in revised form 24th July, 2019 Accepted 26th August, 2019 Published online 30st September, 2019

Key Words:

Avulsion, Dental, Medical, Interns.

*Corresponding author: Dr. Deepak Jha

ABSTRACT

Aim: The aim of this study was to investigate knowledge and attitude of medical interns and dental interns regarding emergency management of avulsed teeth. Method: 40 medical interns and 40 dental interns were surveyed. All surveyed participants had served in either hospitals or dental centres with emergency department duties. Informed consent was sought from all the participants. Data was collected using a self- administered questionnaire. Results: Majority of the medical interns (n=36, 90%) surveyed had never received any information on management of tooth avulsion. All dental interns (100%) had received information about emergency management of tooth avulsion. 30% (n=12) of the medical interns demonstrated some knowledge, 70% (n=28) low knowledge and none of the medical interns showed high knowledge. In contrast, 33 dental interns (83%) had high knowledge, 7 (17%) some knowledge, none demonstrated low knowledge. Conclusion: There is a need to improve knowledge of medical interns regarding emergency management of traumatic tooth avulsion.

Copyright©2019, Deepak Jha et al. This is an open access article distributed under the Creative Commons Attribution License, which permits unrestricted use, distribution, and reproduction in any medium, provided the original work is properly cited.

Citation: Dr. Deepak Jha, Dr. Anuradha Pathak and Dr. Haridarshan Singh Sidhu, 2019. "Evaluation of various marketed formulations of boswellia by RP-HPLC and HPTLC", International Journal of Current Research, 11, (09), 6925-6929.

INTRODUCTION

Traumatic dental injuries occur frequently in children and young adolescents. These injuries mostly occur during sportsrelated injuries in schools, playgrounds, road traffic accidents, physical violence. The consequences of traumatic dental injuries range from minor subluxation to more complicated intrusion or avulsion injuries. Tooth avulsion is the complete displacement of a tooth from its socket due to accidental or non-accidental injury. Avulsion of permanent teeth accounts for 0.5-3% of all dental injuries (Glendor et al., 1996; Andreasen et al., 2007). Avulsion of permanent teeth mostly occurs between the age of 7 and 9 years and the maxillary permanent central incisors are the teeth mostly involved (Andreasen and Andreasen, 1994; Cho and Cheng, 2002; Robertson and Noren, 2001; Caldas and Burgos, 2001). The prognosis of an avulsed tooth is very much dependent upon the immediate actions taken at the place of accident (Andreasen et al., 2007; Andreasen and Andreasen, 1990; Peterson et al., 1998; Trope, 2002; Andreasen et al., 2002). Avulsed permanent teeth can be saved if replanted immediately or stored in a physiologic solution such as saline, milk or even saliva until professional help is obtained (Andreasen et al., 1994; Andreasen and Andreasen, 1990; Peterson et al., 1998; Trope, 2002; Andreasen et al., 2002; Andersson et al., 1990). The main challenge in replantation of an avulsed tooth is in maintaining the vitality of the periodontal ligament cell layer. Loss of an anterior tooth in early ages of life results in functional, aesthetic consequences and may have severe

psychological consequences in the child. Medical professionals are often the first to attend victims of traumatic injuries, either at the site of accident or at hospital emergency departments. But due to lack of adequate knowledge cases of tooth avulsion are either ignored or prompt referral to the dentist is not done at the earliest. This leads to delaying of the treatment and further jeopardizing the prognosis. Medical physicians with adequate knowledge, skills of the treatment of avulsed tooth will play a vital role in providing initial first aid and timely referral to the dental specialists. Hence, emphasis must be given to improve the knowledge and awareness regarding emergency management of dental avulsion among medical interns. The aim of this study was to investigate knowledge and attitude of medical interns and dental interns regarding emergency management of avulsed teeth.

MATERIALS AND METHODS

A total of 40 medical interns and 40 dental interns were randomly chosen for the study. Informed consent was obtained from all the participants. A questionnaire consisting of several multiple choice questions was distributed to the participants. The questionnaires were filled up by the participants under the supervision of the author. The questionnaires were collected immediately after the participants had answered the questions. The questionnaire was divided into three parts. The first part consisted of questions on information about personal details, i.e., gender, medical or dental intern. Part II composed of 10 questions which enquired about the knowledge regarding

Table 1. Knowledge regarding emergency management of tooth avulsion

Questions	Responses	Medical	Dental
		Interns	Interns
1. Have you ever received any information on	YES	36	40
what to do if a tooth is knocked out?	NO	4	0
2. Can you differentiate between a primary and	YES	20	40
permanent tooth?	NO	20	0
3. What would you prefer in order to rule out	(a) It is enough to check if the child has begun coughing	2	0
aspiration of an avulsed tooth?	(b) It is enough to check lung ventilation with a stethoscope	8	0
1	(c) A chest radiograph should be taken	25	35
	(d) Bronchoscopy is required	0	5
	(e) Do not know	5	0
4. What is your opinion on replantation of	(a) Yes, in any circumstances.	2	0
avulsed primary teeth?	(b) Yes, except in the case of an unconscious patient or severe systemic	5	0
1 3	conditions.		
	(c) Yes, except in the case of avulsion of multiple teeth.	0	0
	(d) No, in any circumstances.	8	40
	(e) No opinion.	25	0
5. What is your opinion on replantation of	(a) Yes, in any circumstances.	3	0
avulsed permanent teeth?	(b) Yes, except in the case of an unconscious patient or severe systemic	10	35
r	conditions.		
	(c) Yes, except in the case of avulsion of multiple teeth.	4	5
	(d) No, in any circumstances.	2	0
	(e) No opinion.	21	Ö
6. You are informed by telephone that a child	(a) Wrap the tooth in a clean piece of gauze or handkerchief and look for a		
was injured and permanent tooth is avulsed.	dentist quickly	22	0
Which of the following will you recommend to	(b) Replace the tooth back in the mouth as soon as possible and seek a dentist	4	27
the parents?	(c) Put the tooth in cold and fresh milk and look for a dentist	5	13
· · · · · · ·	(d) Do not know	9	0
7. How urgent do you think professional help	(a) Within 20 minutes	16	32
should be sought in case of a tooth avulsion?	(b) Within a few hours	20	8
8	(c) Within a day	2	0
	(d) No need to seek professional help if bleeding has ceased	2	0
8. You found the avulsed tooth and it is dirty.	(a) Throw it away because it is dirty	9	0
What would you do?	(b) Wipe the tooth with tissue paper or towel	3	0
The House you do.	(c) Clean the tooth with isopropyl alcohol or soap and water and a brush	15	3
	(d) Rinse the tooth under tap water gently without scrubbing it	2	37
	(e) Do not know	11	0
9. If you find an avulsed tooth, how would you	(a) By the crown	0	40
handle the tooth?	(b) By the root	0	0
	(c) Anywhere	20	0
	(d) Not sure	20	ő
10. If the avulsed tooth could not be replanted on	(a) Fresh cold milk	6	26
the site of injury, what would be the most	(b) Tap water	3	0
suitable medium for storage and transfer to the	(c) Isotonic saline	11	3
dental office ?	(d) Saliva	2	11
	(e) Allow the tooth to dry and cover in sterile gauze	2	0
	(f) No idea what medium to use	16	0
	(-) milet illocatetii to ano	10	

Table 2. Attitude regarding emergency management of tooth avulsion

Questions	Responses	Medical interns	Dental interns
1. If you were at a site when someone has an avulsed tooth,	(a) Call for help and take no other action because you lack	30	5
you would	knowledge and training		
	(b) Call for help and take no other action because you are	7	2
	concerned about medico legal consequences		
	(c) Be confident and replant the tooth	3	33
	(d) Not confident but still would attempt to replant the tooth	0	0
2. How important do you think is the knowledge of dental	(a) Very important/important	5	40
trauma management in your clinical practice?	(b) Good to know	12	0
	(c) Not important as I am not a dentist	23	0
3. Do you think dental trauma management should be covered	YES	18	40
in your undergraduate course?	NO	22	0

emergency management of tooth avulsion. The questions were formulated such that following fields of knowledge were assessed:

- Proper cleaning technique of a contaminated avulsed tooth before replantation
- Appropriate storage media for an avulsed tooth
- Differentiation between a primary and permanent tooth
- Critical extra-alveolar time of an avulsed tooth

Part III consisted of three questions which assessed the attitude of the participants regarding emergency management of tooth avulsion.

The data was collected and descriptive statistics were obtained. Study data was analyzed using SPSS. The chi-square test was also used to analyse the data. Statistically significant differences were assumed when P < 0.05. Knowledge level was assessed by scoring of the participant's answers. A score

of 1 was granted to the most correct option. A total score of 10 points indicated full knowledge while a score of 0 indicated no knowledge. Between these two scores a scale of high knowledge (8-10 points), some knowledge (4-7 points) and low knowledge (0-3) was formulated.

RESULTS

The study sample comprised a total of 80 interns from medical and dental institutions. There were 40 interns from medical institution and 40 interns from dental institution.

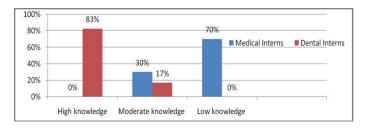

Figure 1. Knowledge level regarding emergency management of tooth avulsion

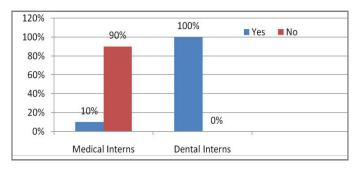

Figure 2. 90% of medical interns surveyed never received any information on management of tooth avulsion. All dental interns (n=40) had received information about it.

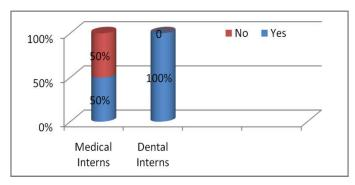

Figure 3. Only 50 % of medical interns were confident that they could differentiate between primary and permanent teeth.

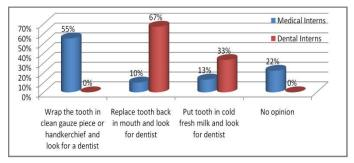

Figure 4. What should be recommended if intern is informed on telephone that a child is injured and permanent tooth has been knocked out?

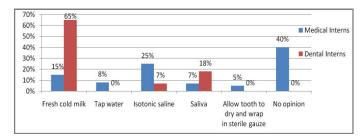

Figure 5. Responses for most suitable storage media for storage and transfer to dental office

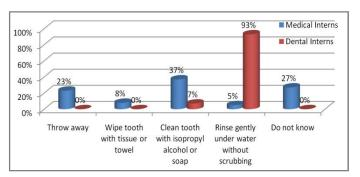

Figure 5. What should be done if an avulsed tooth is found to be dirty??

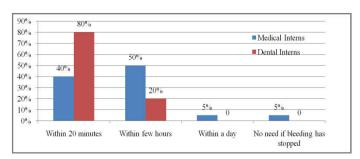

Figure 7. Responses for how urgent should professional help be sought in case of tooth avulsion

DISCUSSION

This study provides information about the level of knowledge and attitude of medical and dental interns regarding emergency management of an avulsed tooth. The results of this study indicate that only the dental interns possessed high knowledge about emergency management of dental avulsion.

Fig. 1 shows the level of knowledge regarding emergency management of tooth avulsion among medical and dental interns. Majority of the medical interns, 70% (n=28) showed low level of knowledge, only a few 30% (n=12) showed some level of knowledge and none of the medical interns had high level of knowledge regarding the emergency management of dental avulsion. In contrast, nearly 83% of dental interns had high knowledge and 17% showed some level of knowledge. None of the dental interns showed low level of knowledge. A study conducted by Eby Varghese *et al.* (2017) reported that 98.4% of medical students had low knowledge and 1.6% of medical students had some knowledge on emergency management of tooth avulsion. The results of this study are in line with the results of studies done by Eby Varghese *et al.* (2017); Diaz *et al.* (2009), Lin *et al.* (2006).

Fig. 2 shows that a majority (90%) of medical interns had never received any knowledge regarding emergency

management of dental avulsion injuries. This study shows that only 10% of the medical interns reported that they had some information about management of tooth avulsion, but majority among these stated that they had received this information through medical literatures. In contrast, all 100% of dental interns had received prior information regarding emergency management of tooth avulsion. The dental interns had received this information through their undergraduate curriculum. Abu-Dawood *et al.* (2007) in their study reported that 83.3% of medical professionals had never received any information or training regarding what to do if a permanent tooth is avulsed. Hence, this study indicates lack of knowledge regarding management of dental avulsion injuries among the medical professionals.

Fig. 3 shows that only half (50%) of the medical interns were confident that they could differentiate between primary and permanent teeth. In contrast, all the dental interns (100%) were confident in differentiating between primary and permanent teeth. In this study, almost 50% of medical interns had no opinion whether a primary tooth should be replanted (Table 1). 100% of dental interns had the knowledge that avulsed primary tooth must not be replanted under any circumstances (Table 1). The management of avulsion of primary teeth is different than that for permanent teeth. Wherein avulsed permanent teeth should be replanted, primary avulsed teeth are not indicated for reimplantation. Reimplantation of primary teeth shows high failure rates because of pulp necrosis, infection and there is always a possibility of damage to the permanent tooth during the procedure (Andreasen et al., 1990; Wilson, 1995).

Fig. 4 shows data about what the study groups would recommend if they were informed about avulsion of permanent teeth of a child on the telephone. 55% of medical interns were of the view that avulsed tooth should be wrapped in gauze or a clean handkerchief. 22% of medical interns had no opinion regarding what to do in such instances. 13% were of the view of placing the tooth in cold fresh milk. Only 10% (n=4) of medical interns responded that avulsed permanent tooth can be placed into the child's mouth until the child is brought to a dentist. In contrast, majority 67% of dental interns had the opinion that avulsed permanent tooth can be placed into the child's mouth until the child is brought to a dentist. Remaining 33% were of the view of placing the tooth in cold fresh milk.

Fig. 5 shows data regarding responses for most suitable storage media for avulsed tooth. Majority 40% of medical interns responded that they had no knowledge regarding storage of avulsed tooth. 25% were of the view of placing tooth in isotonic saline medium. 15% replied with fresh cold milk as their preferred option. 8% were of the view of placing it in tap water. 5% thought that the tooth could be allowed to dry by wrapping in gauze. 7% had the opinion of using saliva as a storage media. Among the dental interns, 65% responded with fresh cold milk as their preferred choice. 18% were of the view of placing the tooth in saliva. 7% of dental interns were of the view of placing the tooth in isotonic saline for storage.

Transport and storage of an avulsed tooth is of importance in maintaining the vitality of the periodontal cells of the avulsed tooth. In this study, knowledge regarding appropriate storage media was found to vary considerably among the study groups. It was observed that the dental interns were aware of physiologic media such as milk, saliva and saline but such knowledge was lacking in the medical interns. Milk can be

used as a storage media in cases of tooth avulsion for a short period of time. The pH and osmolality of milk are compatible to the cells of PDL and so it can be used as a storage media for avulsed tooth for a short period of time. Studies by Blomlof (1983), Trope and Friedman (1992) recommend that milk acts as an excellent storage media for 6 hours. Saliva present in the oral cavity can be used as a storage medium for a short period of time until the patient is brought to the dentist. Placing the tooth back in the mouth is advantageous as it will prevent drying of the teeth, thereby, preventing destruction of the PDL cells. Wrapping the tooth in a gauze piece or handkerchief would cause drying of the teeth which will lead to rapid destruction of the PDL cells.

Fig. 6 shows knowledge about what should be done if an avulsed tooth has become dirty. Majority 37% of medical interns responded that they would clean a dirty avulsed tooth with isopropyl alcohol or soap solution. Also, 23% responded that they would throw away an avulsed tooth as it had become dirty. 27% of medical interns had no opinion regarding management of dirty avulsed tooth. 8% were of the view of wiping the tooth with tissue or towel. Only 5% of medical interns had the view that dirty avulsed tooth should be rinsed gently under running water without scrubbing action. In contrast, majority 93% of dental interns had the opinion that dirty avulsed tooth should be rinsed gently under running water without scrubbing action. IADT guidelines for the management of dental trauma state that the avulsed tooth should be gently rinsed without any scrubbing action under physiologic solutions as scrubbing action could cause damage to the PDL cells.

Fig 7 shows knowledge about how urgent professional help should be sought after avulsion injury. 50% of medical interns responded that professional help could be sought within few hours of the injury. 40% of medical interns had the view that help should be sought within the first 20mins following injury. 5% answered that help could be sought within a day's time. 5% of medical interns had the opinion that no professional help was required if bleeding from the avulsed socket had ceased. In contrast, majority 80% of dental interns were of the opinion that professional help should be sought within first 20 minutes after the avulsion injury has occurred. 20% had the view that help should be sought within few hours after the injury. Extra oral dry time plays an important role in the prognosis of avulsed tooth. The vitality of PDL cells is important for the success of replantation. Longer extra-oral dry time causes rapid destruction of the PDL cells. The guidelines for the management of dental trauma published by the International Association for Dental Traumatology (IADT) recommend the immediate replantation of a tooth to obtain the best prognosis (Andersson et al., 2012). The results of this study indicate an important implication which is to include educational programs, campaign and seminars to broaden and increase the knowledge of medical personnel regarding emergency management of dental trauma and especially, dental avulsion injuries.

Conclusion

Majority of medical interns participating in the present study had low knowledge regarding the emergency management of tooth avulsion. Medical professionals are most often the first to attend to cases of traumatic injuries, maybe at the site of accident or hospital emergency departments. Most of these

traumatic injuries involve trauma to dentofacial structures. Dental injuries like avulsion of permanent teeth have a favourable prognosis, but this heavily depends upon the actions taken in the emergency phase. This study including various other studies have shown that medical professionals, medical students and medical interns have low knowledge in the emergency management of tooth avulsion. Hence it is of utmost importance that medical interns, who would later serve as medical professionals must have sound knowledge on the emergency management of dental trauma, especially that of avulsed teeth. This can be achieved by incorporating information about emergency management of dental trauma in the undergraduate curriculum of medical students. Such information can also be taught by means of lectures, clinical postings in hospital-based dental clinics, or first-aid workshops on dental trauma. Also, posters about basic first aid treatment pertaining to dental avulsion can be provided in the emergency units. This would enable the medical interns to act efficiently and effectively, thereby reducing the extra-alveolar time and in return, contributing to the better prognosis of avulsed teeth.

REFERENCES

- Abu-Dawoud M, Al-Enezi B, Andersson L. 2007. Knowledge of emergency management of avulsed teeth among young physicians and dentists. *Dental Traumatology.*, 23:348–355
- Andersson L, Andreasen JO, Day P, Heithersay G, Trope M, Diangelis AJ, Kenny DJ, Sigurdsson A, Bourguignon C, Flores MT, Hicks ML, Lenzi AR, Malmgren B, Moule AJ. 2012. Tsukibosh: International Association of Dental Traumatology guidelines for the management of traumatic dental injuries: 2. Avulsion of permanent teeth. *Dent Traumatol.*, 28:88–96.
- Andersson L, Bodin I. 1990. Avulsed human teeth replanted within 15 minutes a long-term clinical follow-up study. *Endod Dent Traumatol.*, 6:37–42.
- Andreasen JO, Andreasen FM, Andersson L, editors, 2007. Textbook and color atlas of traumatic injuries to the teeth, 4th edn. Oxford, UK: Wiley- Blackwell, 444–488
- Andreasen JO, Andreasen FM, Skeie A, Hjorting-Hansen E, Schwartz O. 2002. Effect of treatment delay upon pulp and periodontal healing of traumatic dental injuries a review article. *Dent Traumatol.*, 18:116–128.
- Andreasen JO, Andreasen FM. 1990. Essentials of Traumatic Injuries to The Teeth, 1st edn, 141–154.

- Andreasen JO, Andreasen FM. 1994. Text book and color atlas of traumatic injuries to the teeth, 3rd edn.
- Andreasen JO, Andreasen FM. 1999. Traumatic dental injuries –A Manual, 1st edn., 40–43.
- Blomlöf L, Lindskog S, Andersson L, Hedström KG, Hammarström L. 1983. Storage of experimentally avulsed teeth in milk prior to replantation. *Journal of Dental Research*, 62: 912-916.
- Caldas AF Jr, Burgos ME. 2001. A retrospective study of traumatic dental injuries in a Brazilian dental trauma clinic. *Dent Traumatol.*, 17:250–253.
- Cho SY, Cheng AC. 2002. Replantation of an avulsed incisor after prolonged dry storage: a case report. *J Can Dent Assoc.*, 68:297–300.
- Díaz J, Bustos L, Herrera S, Sepulveda J. 2009. Knowledge of the management of paediatric dental traumas by non-dental professionals in emergency rooms in South Araucanía, Temuco, Chile. *Dent Traumatol.*, 25(6):611-619.
- Glendor U, Halling A, Andersson L, Eilert-Peterson E. 1996. Incidence of traumatic tooth injuries in children and adolescents in the county of Va"stmanland, Sweden. *Swed Dent J.*, 20:15–28.
- Lin S, Levin L, Emodi O, Fuss Z, Peled M. 206. Physician and emergency medical technicians' knowledge and experience regarding dental trauma. *Dent Traumatol.*, 22(3):124-126.
- Peterson L, Ellis E, Hupp J, Tucker M, editors, 1998. Contemporary oral and maxillofacial surgery, 3rd edn., 569–577.
- Robertson A, Noren JG. 2001. Knowledge-based system forstructured examination, diagnosis and therapy in treatment of traumatised teeth. *Dent Traumatol.*, 17:5–9.
- Trope M, Friedman S. 1992. Periodontal healing of replanted dog teeth stored in Viaspan, milk and Hank's balanced salt solution. *Dental Traumatology*, 183-188
- Trope M. 2002. Clinical management of the avulsed tooth: present strategies and future directions. *Dent Traumatol*, 18:1–11.
- Varghese E, Zhen-Ying JN, Law LL, Samson RS, Soe HHK. 2017. Knowledge, Attitude, and Practice of Emergency Management of Tooth Avulsion among Medical Students in Melaka, Malaysia: A Cross-sectional Study. World J Dent., 8(4):273-280
- Wilson CFG. 1995. Management of trauma to primary and developing teeth in traumatic injuries to the teeth. *Dent Clin North Am.*, 39:145.
