

INTERNATIONAL JOURNAL OF CURRENT RESEARCH

International Journal of Current Research Vol. 12, Issue, 02, pp.10092-10093, February, 2020

DOI: https://doi.org/10.24941/ijcr.37915.02.2020

RESEARCH ARTICLE

MOLLUSCUM CONTAGIOSUM PRESENTING AS A POLYP IN MUCOCUTANEOUS JUNCTION OF NASAL SEPTUM – A RARE CASE

Girish Nandan, *Neelam Gupta, Anchal Bhola, Jasbir Singh, Neetu and Mehak

Department of Pathology, Maharishi Markandeshwar Medical College & Hospital, Kumarhatti, Solan (HP) 173229, India

ARTICLE INFO

Article History:

Received 14th November, 2019 Received in revised form 20th December, 2019 Accepted 09th January, 2020 Published online 28th February, 2020

Key Words:

Molluscum contagiosum, Nasal Septum, Nonimmunocompromised Status.

ABSTRACT

Molluscum contagiosum occurs worldwide. It is seen most commonly in children, but it may be found in persons of allages. It consists of a variable number of small, discrete, waxy, skin-colored, domeshaped papules, usually 2 to 5 mm in size. A 19 year old male patient presented to the ENT OPD with complaint of small nodule in the mucocutaneous junction of nasal septum for 6 month. Histopathology of excised nodule revealed hyperkeratosis, parakeratosis, acanthosis, elongation of rete ridges, ulcer formation and follicular plugging. Stratum corneum and stratum malpighian shows presence of eosinophilic intracellular molluscum bodies.

Copyright © 2020, Girish Nandan et al. This is an open access article distributed under the Creative Commons Attribution License, which permits unrestricted use, distribution, and reproduction in any medium, provided the original work is properly cited.

Citation: Girish Nandan, Neelam Gupta, Anchal Bhola, Jasbir Singh, Neetu and Mehak. 2020. "Molluscum contagiosum presenting as a polyp in mucocutaneous junction of nasal septum – A rare case", International Journal of Current Research, 12, (02), 10092-10093.

INTRODUCTION

Molluscum contagiosum is a DNA virus from the poxvirus group and is responsible forthis epidermal and mucous membrane infection that involves the face. It is not contagious and occurs in temperate climates. Profuse eruptions are seen in immunocompromised adults and patients with the acquired immunodeficiency syndrome (Michel, 2008). Molluscum contagiosum in the nasal septum is very rare. Our case had an incidental histopathological finding of molluscum bodies in nasal septum without any immunocompromised state

CASE REPORT

A 19 year male presented with complaint of small nodule in the mucocutaneous junction of nasal septum which bleeds on touch for six month. History of epistaxis from nasal mass was present. Routine investigations was with in normal limits. On gross examination a grey white small nodule measuring around 0.5x0.5x0.4cm was received. Histopathological examination of excised mass revealed hyperkeratosis, parakeratosis, acanthosis, elongation of rete ridges, ulcer formation and follicular plugging.

*Corresponding author: Neelam Gupta,

Department of Pathology, Maharishi Markandeshwar Medical College & Hospital, Kumarhatti, Solan (HP) 173229, India.

Stratum corneum and stratum malpighian layers show the presence of eosinophilic intracellular molluscum bodies.

DISCUSSION

Molluscum contagiosum virus (MCV) is a poxvirus that causes tumor-like skin lesions and these features characterize the inflammatory response in lesions that will likely undergo spontaneous regression (Swiecki, 2011). Molluscum contagiosum (MC), also called as water warts. Lesions are flesh-colored, dome-shaped, and pearly in appearance. They are often 1-5 mm in diameter, with a dimpled center (umbilicated) (Likness, 2011). Molluscum lesions are most commonly found on the face, arms, legs, torso, and armpits in children. Adults typically have molluscum lesions in the genital region and this is considered to be a sexually transmitted infection; because of this, if genital lesions are found on a child, sexual abuse should be suspected. In about 10% of the cases, eczema develops around the lesions. Onset of the lesions is around seven weeks after infection (Naif et al., 2018). These lesions are generally not painful, but they may itch or become irritated. Picking or scratching the bumps may lead to a spread of the viral infection (Basta-Juzbašić, 2014). Molluscum contagiosum virus (MCV) infects preadolescent children and sexually active adults, frequently causing a disfiguring cutaneous disease in immunosuppressed HIVinfected individuals (Buller, 1995).

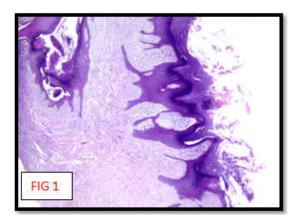

Figure 1. Scanner view (H&E STAIN) showing presence of eosinophilic molluscum bodies in stratum corneum

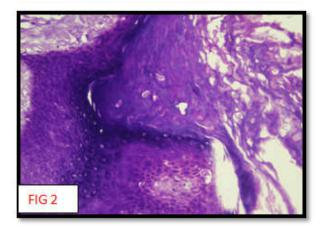

Figure 2. 400 X (H & Stain) Show Hyperkeratosis And Presence Of Eosinophilic Molluscum Bodies In Stratum Corneum

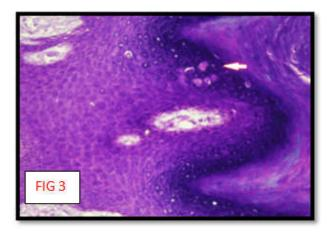

Figure 3. 400 x (h &e stain) arrow pointing toward eosinophilic molluscum bodies in stratum malpighian layer

Molecular-based diagnostic assay would be feasible in cases where diagnosis is necessary. For diagnostic purpose PCR reaction amplifying 393-bp- and 575-bp-long regions from MCV genome can also be used for the detection. Saral Y et al studied 61 cases molluscum cases (100%) included in the study contained MCV genetic material as demonstrated by the presence of 393- and 575-bp-long PCR amplified products (Saral, 2006). Molluscum contagiosum can form confluent lesions on the eyelids in patients with AIDS, which may cause a keratoconjunctivitis. Local removal of molluscum eyelid nodules appears to be of limited long-term value in patients

with T-cell immunodeficiency (Robinson, 1992). It is rarely associated with other skin diseases, especially cutaneous neoplasms. 578 Molluscum contagiosum cases examined in the Laboratory of Dermatopathology of the University Hospitals of Strasbourg and showed the locations of MC were as follows: head and neck (34.7%), trunk (27.1%), lower limbs (20.7%), upper limbs (8.7%), and genitalia (3.8%) (Cribier, 2001). The possibility of MC bodies in nasal septum is mainly seen in immunocompromised adults and patients with acquired immunodeficiency syndromes. But on inquiring from the patient and reviewing all the previous laboratory findings, the patient was not suffering from any such manifestation. In the absence of any known cause of MC, this case should be described as molluscum contagiosum at unfamiliar localisation in the mucocutaneous junction of nasal septum.

Conclusion

More studies are required to be undertaken for such incidental finding as not much literature is available regarding molluscum contagiosum bodies in the nasal septum. Although it is a very rare site for molluscum contagiosum and an incidental finding but the histopathologist should keep in mind that such rare cases can be seen in the practice and should not be ignored and carefully examined and diagnosed .

REFERENCES

Basta-Juzbašić A., Čeović R.2014. Chancroid, lymphogranulomavenereum, granuloma inguinale, genital herpes simplex infection, and molluscumcontagiosum. *Clinics in dermatology*. Mar 1;32(2):290-8.

Buller RM, Burnett J, Chen W, Kreider J. 1995. Replication of molluscumcontagiosum virus. *Virology*. Nov 1;213(2):655-9.

Cribier B., Scrivener Y., Grosshans E. 2001. Molluscumcontagiosum: histologic patterns and associated lesions: a study of 578 cases. *The American journal of dermatopathology*. Apr 1;23(2):99-103

Faris C. Scott-Brown's Otorhinolaryngology, Head and Neck Surgery, 7th edn.

Likness LP. Common dermatologic infections in athletes and return-to-play guidelines. The Journal of the American Osteopathic Association. 2011 Jun 1;111(6):373-9.

Michel O Connell, 2008. Condition of external nose,In: Michael Gleeson(eds), Scott-Brown's Otorhinolaryngology, Head and Neck Surgery,7th edition, Great Britain, Hodder Arnold, ,1701

Naif A, Ali Y, Yaseen H, Hassan B. 2018. MolluscumContagiosum in Iraqi Patients. International *Journal of Research in Pharmaceutical Sciences*. Oct 12;9(4):1358-61.

Robinson MR., Udell IJ., Garber PF., Perry HD., Streeten BW. 1992. Molluscumcontagiosum of the eyelids in patients with acquired immune deficiency syndrome. *Ophthalmology*. Nov 1;99(11):1745-7.

Saral Y., Kalkan A., Ozdarendeli A., Bulut Y., Doymaz MZ. 2006. Detection of Molluscumcontagiosum virus (MCV) subtype I as a single dominant virus subtype in Molluscum lesions from a Turkish population. *Archives of medical research*. Apr 1;37(3):388-91.

Swiecki M, Colonna M. Disparate Antiviral responses in molluscumcontagiosum virus-induced skin lesions. *Journal of Investigative Dermatology*. 2011 Feb 1;131(2):288-90