

Available online at http://www.journalcra.com

International Journalof Current Research Vol. 14, Issue, 10, pp.22456-22459, October, 2022 DOI: https://doi.org/10.24941/ijr.44113.10.2022 INTERNATIONAL JOURNAL OF CURRENT RESEARCH

CASE REPORT

SUPRASELLAR CHORDOID MENINGIOMA- HISTOLOGICAL MIMICKER OF CHORDOID TUMORS: A RARE CASE REPORT

Mahboob Hasan¹, Bushra Siddiqui², Zeeshan Nahid^{3,*}, Shahbaz Faridi⁴ and Nuzra Fazal⁵

¹Professor, Department of Pathology, Jawaharlal Nehru Medical College, AMU, Aligarh, Uttar Pradesh, India; ²Assistant Professor, Department of Pathology, Jawaharlal Nehru Medical College, AMU, Aligarh, Uttar Pradesh, India; ³Senior resident, Department of Pathology, Jawaharlal Nehru Medical College, AMU, Aligarh, Uttar Pradesh, India; ⁴Assistant Professor, Department of Surgery, Jawaharlal Nehru Medical College, AMU, Aligarh, Uttar Pradesh, India; ⁵Junior resident, Department of Pathology, Jawaharlal Nehru Medical College, AMU, Aligarh, Aligarh, Uttar Pradesh, India; ⁵Junior resident, Department of Pathology, Jawaharlal Nehru Medical College, AMU, Aligarh, Uttar Pradesh, India

We present a case of a 40 year old male who presented to the neuro clinics with the complaints of

headache for three months. The clinic-radiological differential diagnoses were Craniopharyngioma,

Pituitary macroadenoma, meningioma, chordoma and Epidermoid cyst. On histopathological and

detailed immun ohisto chemical examination, this case was diagnosed as Chordoid meningio ma. Since

the chordoid features are related with a rapid recurrence after incomplete removal, meticulous histopathological and immunohistological examination is crucial for the adequate postoperative

ABSTRACT

ARTICLE INFO

Article History: Received 20th July, 2022 Received in revised form 17th August, 2022 Accepted 19th September, 2022 Published online 22nd October, 2022

Key words:

Chordoid Meningioma, Immunohistochemistry, Chordoma.

*Corresponding Author: Zeeshan Nahid

Copyright©2022, Mahboob Hasan et al. This is an open access article distributed under the Creative Commons Attribution License, which permits unrestricted use, distribution, and reproduction in any medium, provided the original work is properly cited.

Citation: Mahboob Hasan, Bushra Siddiqui, Zeeshan Nahid, Shahbaz Faridi and Nuzra Fazal. 2022. "Suprasellar chordoid meningioma- histological mimicker of chordoid tumors: a rare case report". International Journal of Current Research, 14, (10), 22456-22459.

INTRODUCTION

Meningio mas are dural-based neoplasms that account for $\sim 37\%$ of intracranialtumors in the adult population (Wang, 2021) They can occur anywhere within the central nervous system and have a predilection for females (Saraf, 2011) Meningiomas has been classified into 3 grades according to WHO, based on increased risk of recurrence and its associated mortality in grade III tumors has been observed. Although most tumors are categorized as low-grade (Nanda. 2017). Meningiomas originate from arachnoid cap cells, (Tol and, 2021) and are the most common primary neoplasms of the central nervous system with an annual incidence of 8.83 per 100 000 (Reynoso-Noverón, 2021). Most meningiomas occur over the age of 65 yr, with frequency continuously increasing in subsequent years.⁽⁴⁾ Of note, males generally tend to have higher-grade tumors as compared to females (Toland, 2021; Perry, 1997). The majority of tumors are supratentonial. mostly localizing to parasagittal, falcine, and skull base (Cucu, 2019) Un common sites include intraventricular, orbit, intraosseous, and subcutis/dermis of the scalp. Although meningiomas are known as benign tumors, they are up to 15% atypical and up to 2% anaplastic (Arslantas, 2002).

Common symptoms are headache, focal cranial nerve deficiency, seizures, cognitive change and weakness and sometimes asymptomatic (Geçit, 2022). Meningio mas account for about 1% of sellar masses. Although they can mimic pituitary adenomas, but are more vascularised and invasive (Kwancharoen, 2014; Hershey, 1993) The term chordoid meningioma was first introduced by Keeps et al., in 1987 to describe a meninges tumour in young patients associated with microcytic anemia and/or dysgammaglobulinemia (Sangoi, 2009) Chordoid meningioma (CM) was classified separately for the first time in the 1993 World Health Organization (WHO) classification of tumors of the central nervous system.⁽¹⁴⁾Among grade II group, besides atypical and clear cell meningiomas, the rare type tumors constitutes chordoid meningiomas (CMs). CMs represent approximately less than 1% of intracranial meningiomas.^(14,15) Chordoid meningioma (CM) is a meningioma containing regions that are histologically similar to chordoma, with trabeculae of eosinophilic, vacuolated cells in a myxoid background and corresponds to WHO grade II (Prokopienko, 2022; Ozen, 2004)

Case report: A 40 year male presented to out patient department of neurosurgery with complain of headache for 3 months. He also complained of vomiting as sociated with blurning of bilateral vision.

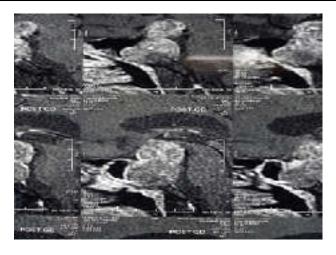

Figure 1. MRI Brain showing suprasellar and sellar mass



Figure 2. Gross image showing multiple creamish white tissue pieces measuring 4x3cms

There was no history of vomitingor no history related to hypergonadismor any sensory and motor weakness. Neurological examination revealed left temporal hemianopia and decreased visual acuity (3/6). Routine laboratory investigations including Hb, MCV, MCH, total protein, albumen, and globulin were all normal. The patient was advised MRI and serum prolactin level. The serum prolactin level was within normal limit of 33.6ng/ml. The MRI findings revealed a large well defined oval shaped T2/ Flair hyperintense mass lesion involving sellar and suprasellar region. Presence of heterogeneous post contrast enhancement noted within the lesion. The lesion is causing enlargement of sella with erosion of sellar floor and clinoid process. The differentials on CE-MRI included Pituitary Adenoma / meningioma /chordoma and epidermoid cyst (Figure1). Further the patient underwent surgery in the department of neurosurgery. We received multiple creamishwhite tissue pieces aggregate measuring4x3 centimetres. (Figure2). Histopathlogical examination revealed ill defined lobular architecture along with sheets, trabecular and chords of cells having moderate amount of eosinophilia to vacuolated cytoplasm, nuclear hyperchromasia and mild to moderate nuclear pleomorphism with interviewing stroma showing lymphocytes. 2-3mitosis/HPF were seen. No necrosis was appreciated (Fig 3,4). The histopathological differentials included chordoma, chordoid glioma, chordoid menigioma. Further immun ohistochemistry advis ed was for the con firmati vehistop athological diagnosis. Immun oh istoch emistry applied were GFAP, EMA, S100, Vimentin, brachyury and Ki-67. The neoplasm came out to be strong membranous positivity for EMA and moderate nuclear and cytoplasmic positivity for S100 IHC (figure 5,6), rendering a confirmative and final diagnosis of chordoid meningioma. Focal and weak cytoplasmic positivity was seen with vimentin.

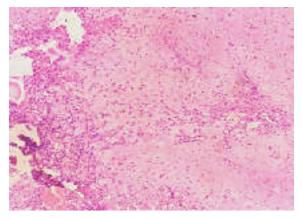

Figure 3. Sheets, trabecular and chords of cells arranges in lobulated architecture (H&E X100)

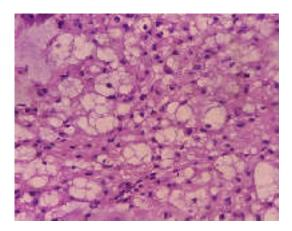

Figure 4. Cells with vacoulated to eosinophilic cytoplasm (H&E X400)

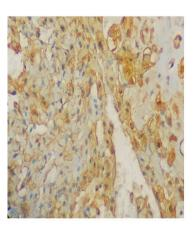

Figure 5. Diff use membra nous EMA positivity (IHC X400)

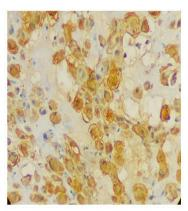

Figure 6. Diff use cytoplasmic and nuclear S100 positivity (IHC X400)

GFAP and brachyury was negative thus excluding the possibility of chordoid glioma and chordoma respectively. Ki-67 was low, <2% indicating a low to grade neoplasm. Following surgery the patient had an unevent ful postoperative recovery. The headache subsided and the visual acuityimproved to 5\6. Further the patient didn't developed similar complain as seen in the past and the post-op period of 6 month was unevent ful.

DISCUSSION

Meningio mas are common intracranial tumors that originate from the arachnoidal cap cell of the meninges and have a large variety of histopathologic appearances (Mawrin, 2010) Most of the histopathological variants are only for descriptive purpose and carry no prognostic significance. However, some subtypes, such as chordoid and clear cell, have different clinical associations or prognostic implications and may show an aggressive clinical behaviour (Lin, 2010). It constitute 13-20% of all primary in tracranialtumors (Epan, 2006). Microscopically, chordoid meningioma exhibits trabeculae of eosinophilic. vacuolated cells in a myxoid background mimicking chordoma (Lane, 2021; Yano, 2020). The present patient also showed histological features like those of chordoma on hematoxylin and eosin staining. However, intracranial chordoma is likely to grow in the skull base or the sella turcica in case of suprasellar chordoma and are more aggressive clinically (Stüer, 2006). The differential diagnosis with chordoma is of particular importance given its often midline skull base location, which can radiographically mimic pituitary adenoma (Lee, 1998; Santegoeds, 2018). The presence of a WHO grade II meningioma, including chordoid meningiomashould guide clinicians down a different management path, possibly resulting in closer follow-up and a lower threshold for re-operation in the event of recurrence.^(14,27) Surgery is the treatment of choice for all grade of meningiomas, and gross total resection should always be the goal of surgery. However, some meningiomas, particularly those involving the cavernous sinus, petroclival region, posterior aspect of the superior sagittal sinus, or optic nerve sheath, cannot be completely removed due to their relationship to vital neural or vascular structures.^(28,29) The recommendation for such circumstances is surgery plus postoperative radiotherapy, especially when dealing with WHO grade II or grade III meningiomas (Song, 2008; Fischer, 2022).

CONCLUSION

Chordoid meningiomas are rare subtype of meningiomas which has an increased propensity to recurr and carry an aggressive clinical behaviour. This subtype has been seen associated with Castleman's Syndrome and can be associated with T-cell rather than B-cell infiltration. This histologic category can be seen in the elderly as opposed to only in younger age groups. In conjunction with clinical and radiographic findings, immun ohisto chemical evaluation with a panel of podoplanin, D2 40, EMA, cytok eratins, GFAP, and CD10 is very helpful in distinguishing chordoid meningiomas from chordoma, chordoid glioma, skeletal myxoid chondrosarcoma, extraskel etal myxoid chondrosarcoma and low-grade chondrosarcoma. Differential diagnosis should be be excluded, as each one of them carry a different clinical course and treatment.

Conflict of interest: No conflict of interest.

REFERENCES

- Wang KY, Chen MM, Lincoln CM. 2021. Adult primary brain neoplasm. including 2016 World Health Organization classification. *Neuroimaging Clinics*. Feb 1:31(1):121-38.
- Saraf S, McCarthy BJ, Villano JL. 2011. Update on meningiomas. *The oncologist*. Nov:16(11):1604-13.
- Nanda A. Bir SC. Maiti TK. Konar SK. Missios S. Guthikonda B. 2017. Relevance of Simpson grading system and recurrence-free

survival after surgerv for World Health Organization Grade I meningioma. *Journal of neurosurgery*. Jan 1;126(1):201-11.

- Toland A. Huntoon K. Dahiva SM. Meningioma: A Pathology Perspective. Neurosurg erv. 2021 Jun 15:89(1):11-21.
- Reynoso-Noverón N, Mohar-Betancourt A, Ortiz-Rafael J. Epidemiology of brain tumors. InPrinciples of Neuro-Oncology 2021 (pp. 15-25). Springer. Cham.
- Toland A, Huntoon K, Dahiya SM. Meningioma: A Pathology Perspective. Neurosurgerv. 2021 Jun 15:89(1):11-21.
- Perrv A. Stafford SL. Scheithauer BW. Suman VJ. Lohse CM. Meningioma grading: an analysis of histologic parameters. The American journal of surgical pathology. 1997 Dec 1;21(12):1455-65.
- Cucu AI, Costea CF, Turliuc MD, Ghiciuc CM, Costachescu B, Popescu R. Dumitrescu GF. Sava A. Tanase DM. Arbore-Sorete R. Poeata I. Anatomical localization of intracranial grade II meningiomas in North-Eastern Romania: our 25-years experience. Romanian Neurosurgery. 2019 Sep 2:232-8.
- Arslantas A. Artan S. Oner U. Durmaz R. Muslumanoglu H. Atasov MA, BASaran N, Tel E. Comparative genomic hybridization analysis of genomic alterations in benign. atvnical and anaplastic meningiomas. Acta neurologicabelgica. 2002 Jun 1;102(2):53-62.
- Geçit T. Yürekli A. Erbas O. Meningioma and Its Treatment: An Update. Journal of Experimental and Basic Medical Sciences. 2022;3(1):42-6.
- Kwancharoen R. Blitz AM. Tavares F. Caturegli P. Gallia GL, Salvatori R. Clinical features of sellar and suprasellar meningiomas. Pituitary. 2014 Aug;17(4):342-8.
- Hershev BL. Subrasellar mass es: diagnosis and differential diagnosis. InSeminars in Ultrasound. CT and MRI 1993 Jun 1 (Vol. 14, No. 3, pp. 215-231). WB Saunders.
- Sangoi AR. Dulai MS. Beck AH. Brat DJ. Vogel H. Distinguishing chordoid meningiomas from their histologic mimics: an immun ohistochemical evaluation. The American journal of surgical pathology. 2009 May:33(5):669.
- Lin JW. Ho JT. Lin YJ. Wu YT. Chordoid meningioma: a clinicop athologic study of 11 cases at a single institution. Journal of neuro-oncology. 2010 Dec:100(3):465-73.
- Wang XO. Mei GH. Zhao L. Li ST. Gong Y. Zhong J. Chen H. Jiang CC. Clinical features and treatment of intracranial chordoid meningioma: a report of 30 cases. Histopathology. 2013 Jun;62(7):1002-17.
- Prokonienko M. Wierzba-Bobrowicz T. Graikowska W. Stenień T. Sobstvl M. Chordoid Meningioma. Case Report and Review of the Literature. Nigerian Journal of Clinical Practice. 2022 Jan 1:25(1):1.
- OzenO. Sar A. Atalav B. Altunörs N. Demirhan B. Chordoid meningioma: rare variant of meningioma. Neuropathology. 2004 Sep: 24(3):243-7.
- Song KS. Park SH. Cho BK. Wang KC. Phi JH. Kim SK. Third ventricular chordoid meningioma in a child: case report. Journal of Neurosurgery: Pediatrics. 2008 Oct 1:2(4):269-72.
- Mawrin C. Perrv A. Pathological classification and molecular genetics of meningiomas. Journal of neuro-oncology. 2010 Sen: 99(3):379-91.
- Lin JW. Ho JT. Lin YJ. Wu YT. Chordoid meningioma: a clinicop athologic study of 11 cases at a single institution. Journal of neuro-oncology. 2010 Dec:100(3):465-73.
- Epari S. Sharma MC. Sarkar C. Garg A. Gupta A. Mehta VS. Chordoid meningioma, an uncommon variant of meningioma: a clinicopathologic study of 12 cases. Journal of neuro-oncology. 2006 Jul;78(3):263-9.
- Lane KA, Bilyk JR, Jakobiec FA. Mesenchymal, fibroosseous, and cartilaginous orbital tumors. InAlbert and Jakobiec's Principles and Practice of Ophthalmology 2021 Jul 28 (pp. 1-65). Cham: Springer International Publishing.
- Yano H. Shinoda J. Hara A. Shimokawa K. Sakai N. Chordoid meningioma. Brain tumor pathology. 2000 Oct;17(3):153-7.
- Stüer C. Schramm J. Schaller C. Skull base chordomas: management and results. Neurologia medico-chirurgica. 2006;46(3):118-25.

- Lee HJ. Kalnin AJ. Holodnv AI. Schulder M. Grigorian A. Sharer LR. Hemorrhagic chondroid chordoma mimicking pituitary apoplexy. Neuroradiologv. 1998 Nov:40(11):720-3.
- Santegoeds RG. Temel Y. Beckervordersandforth JC. Van Overbeeke JJ, Hoeberigs CM. State-of-the-art imaging in human chordoma of the skull base. Current radiology reports. 2018 Mav:6(5):1-2.
- Skan dalakis GP. Rivera DR. Rizea CD. Bouras A. Jesu Rai JG. Bozec D, Hadjipanayis CG. 2020. Hyperthermia treatment advances for brain tumors. *International Journal of Hyperthermia*. Jul 31;37(2):3-19.
- Almeftv R. Dunn IF. Pravdenkova S. Abolfotoh M. Al-Meftv O. 2014. True petro dival meningiomas: results of surgical management. *Journal of neurosurg erv*. Jan 1:120(1):40-51.
- Couldwell WT. Raheia A. 2022. Cavernous Sinus Meningioma. InContemporary Skull Base Surgery (pp. 347-364). Springer, Cham.
- Fischer GF. Brügge D. Andratschke N. Baumert BG. Bosetti DG, Caparrotti F, Herrmann E, Papachristofilou A, Rogers S, Schwyzer L. Zwahlen DR. 2022. Postoperative radiotherapy for meningiomas-a decision-making analysis. BMC cancer. Dec;22(1):1-0.
