



International Journal of Current Research Vol. 7, Issue, 04, pp.14625-14626, April, 2015

RESEARCH ARTICLE

A Case of vaginal cuff dehiscence with bowel evisceration after five years from hysterectomy Aydoğmus S., Tanrisever, G. G. G., Guven, C., Aydogmus H. and Kelekci, S.

¹İzmir Katip Çelebi University School of Medicine, Department of Gynaecology and Obstetrics ²Izmir Atatürk Research and Training Hospital, Department of Gynaecology and Obstetrics, ³Ege University School of Medicine, Department of Gynaecology and Obstetrics

ARTICLE INFO

Article History:

Received 22nd January, 2015 Received in revised form 15th February, 2015 Accepted 19th March, 2015 Published online 28th April, 2015

Key words:

Hysterectomy, Vaginal vault dehiscence.

ABSTRACT

To report a case of vaginal cuff dehiscence with bowel evisceration after total abdominal hysterectomy and discuss the risk factors, prevention and treatment alternatives of this unusual gynecologic emergency. A 79-year-old woman presented to the emergency clinic with vaginal cuff dehiscence with bowel evisceration, developed 5 years after total abdominal hysterectomy and bilateralsalping ooophorec to my for post menopausal adnexalmass. Approximately 130 cm bowel loops with mesentery from the cecum was torsioned and herniated from eviscerated vaginal cuff. The patient was taken to emergency laparoto my and was prepared in lowlitho to my position. The bowelloops were detorsioned, inducted into abdomen from median inferior incision and vaginal vault was sutured continuously with No.1 vicry l. Second line interrupted sutures of vaginal vault were made with 2.0 polydioxanone sutures. As a result VCD is a rare but serious complication that can be seen in any time after hysterectomy. Further investigations need for its prevention and ideal method of repair.

Copyright © 2015 Serpil Aydogmus. This is an open access article distributed under the Creative Commons Attribution License, which permits unrestricted use, distribution, and reproduction in any medium, provided the original work is properly cited.

INTRODUCTION

Vaginal cuff dehiscence (VCD) is a separation of the vaginal incision after a total hysterectomy, allowing abdominal contents protruding into the vagina. VCD with bowel eviscreation is creation is a serious complication of hysterectomy to my that requires urgent surgical intervention.

Case Report

A 79-year-old hypertensive woman was admitted to emergency clinic with a mass between her legs and severe abdominal pain. She had history of total abdominal hysterectomy (TAH) and salpingooophorectomy bilateral to my for menopausal adnexal mass which was resulted benign five years ago. Her examination demonstrated prolapsed strangulated bowel loops from eviscerated vaginal cuff. She was taken to emergency laparotomy by general surgery and gynecology units. She was prepared in low lithotomy position and herniated bowel loops were washed with warm salin solution (Figure 1a). Abdominal exploration with a median inferiorincision was showed that 130 cm bowel loops with mesentery from the caecum was torsioned and herniated from eviscerated vaginal cuff. The bowel loops was detorsioned, inducted into abdomen and washed with about 2000 ml warm salin solution by general surgery team.

There were no perforation or necrosis in the bowel loops and the perfusion of the bowel loops was improved with time. The vajinal valut was observed as completely separated approximately 3.5-4 cm (Figure 1b).

The bladder peritoneum was detached with sharp dissections from the vaginal vault. After the corner suture, vaginal vault was sutured continuously with No.1 vicryl. Second line interrupted sutures of vaginal vault were made with 2.0 PDS (Figure 1c). She was given total parenteral nutrition, piperacillin –tazobactam, metronidazole and low-molecular weight heparin treatment. Her oral nutrition was began gradually from the post operative sixth day and she was to lerated well. She was discharged at post operatively twelfth day with healing.

DISCUSSION

All patients who had hysterectomytomy must be informed about VCD and must be alert for sudden onset pelvic or abdominal pain accompanied by vaginal bleeding or watery discharge. VCD has been reported as early as 3 days and as late as 30 years post operatively (Cardosi, 1999; Moen, 2003). The mean time for VCD was varied between 6.1 weeksupto 1.6 years (range 2 weeks to 5.4 years) (Agdi *et al.*, 2009).

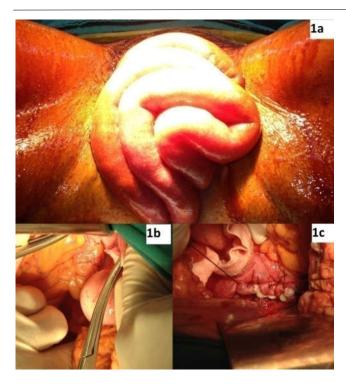

Fig. 1. Cuff dehiscence

The risk factors of VCD are: poor technique, postoperative infection, hematoma, coitus before healing, age, radiotherapy, corticosteroid therapy, trauma, previous aginoplasty, and use of the Valsalva maneuver (Somkuti *et al.*, 1994). Although, many women with VCD have no identify able precipitating event and spontaneous VCD has been reported up to 70% of cases as our case (Croak *et al.*, 2004)

The incidence of VCD is reported in a retrospective study including 12, 398 patients after laparoscopic, abdominal, and vaginal hysterectomies 64%, 21% and 13%, respectively (Uccella *et al.*, 2012). Evisceration occurs in up to 70% of VCD cases (Iaco *et al.*, 2006). Still there is no accepted ideal method for VCD repair with or without evisceration. The surgeon must choose the technique which provide the best tissue approximation and strength of repair.

As a result VCD is a rare but serious complication that can be seen in any time after hysterectomy. Further investigations need for its prevention and ideal method of repair.

REFERENCES

Agdi M, Al-Ghafri W, Antolin R, Arrington J, O'Kelley K, Thomson AJ. and Tulandi T. 2009. Vaginal vault dehiscence after hysterectomy. *J Minim InvasiveGynecol*, 16(3):313–7

Cardosi RJ, Hoffman MS, Roberts WS. and Spellacy WN. 1999. Vaginal eviscreation after hysterectomy in premenopausal women. Obstet Gynecol 94:859.

Croak AJ, Gebhart JB, Klingele CJ, Schroeder G, Lee RA. and Podratz KC. 2004. Characteristics of patients with vaginal rupture and evisceration. *Obstet Gynecol.*, 103(3):572–6

Iaco PD, Ceccaroni M, Alboni C, Roset B, Sansovini M,
D'Alessandro L, Pignotti E. and Aloysio DD. 2006.
Transvaginal evisceration after hysterectomy: is vaginal cuff closure associated with a reduced risk? Eur J Obstet Gynecol Reprod Biol 125(1):134–8

Moen MD, Desai M. and Sulkowski R 2003. Vaginalev is creation managed by transvaginal eviscreation resection and vaginalrepair. *IntUrogynecol J PelvicFloorDysfunct*, 14(3):218–20

Somkuti SG, Vieta PA, Daugherty JF, Hartley LW. and Blackmon EB Jr 1994. Trans vaginal eviscreation after hysterectomy in premenopausal women: a presentation of three cases. Am J Obstet Gynecol., 171:567-8

Uccella S, Ceccaroni M, Cromi A, Malzoni M, Berretta R. and De Iaco P. 2012. Vaginalcuffdehiscence in a series of 12,398 hysterectomies: effect of differenttypes of colpoto my and vaginalclosure. *American Journal of Obstetrics and Gynecology*, 120(3):516–523
