

Available online at http://www.journalcra.com

International Journal of Current Research Vol. 10, Issue, 09, pp.73393-73398, September, 2018 INTERNATIONAL JOURNAL OF CURRENT RESEARCH

# **RESEARCH ARTICLE**

## **NEUROCYSTICERCOSIS: A STUDY OF CLINICAL PROFILE FROM A SERVICES HOSPITAL IN INDIA**

# <sup>1</sup>Dr. Om Prakash Singh, <sup>2</sup>Dr. Pushp Kant Tiwari, <sup>3,\*</sup>Dr. Singh, J.P. and <sup>4</sup>Dr. Rishabh Singh

<sup>1</sup>Associate Professor Pediatrics, Heritage Institute of Medical Sciences, NH- 2 bypass, GT road, Bhadwar, Varanasi – 211311

<sup>2</sup>Professor and H.O.D. Radio diagnosis, Heritage Institute of Medical Sciences, NH- 2 bypass,

GT road, Bhadwar, Varanasi – 211311

<sup>3</sup>Associate Professor, Preventive and Social Medicine, Heritage Institute of Medical Sciences,

NH- 2 bypass, GT road, Bhadwar, Varanasi – 211311

<sup>4</sup>Medical Officer, Military Hospital, Varanasi

#### **ARTICLE INFO**

Received 20th June, 2018

Received in revised form 27<sup>th</sup> July, 2018

Ring Enhancing Lesion,

Parenchymal Lesion,

Accepted 15<sup>th</sup> August, 2018

Published online 30th September, 2018

Article History:

Key Words:

Cysticercus,

Albendazole

Seizures

ABSTRACT

**Introduction:** This study was carried out at a tertiary care services hospital in central India. The main aim of the study was to evaluate the clinical profile, diagnosis, treatment and follow-up in 26 pediatric neurocysticercosis patients over a duration of five years (from Jul 2011 To Jul 2016).

**Materials and Methods:** Detailed history, Clinical features, Computed tomography (CT) and or Magnetic Resonance Imaging scan were the basis of diagnosis of neurocysticercosis along with exclusion of other causes. Patients symptomatic with seizures and active, transitional cysts treated with anticonvulsants, steroids, and albendazole. Seven of the children required multiple courses of albendazole.

**Results:** A total of 26 patients completed this study. Mean age of the presentation was  $9.6 \pm 4.9$  years, 58% of the patients were female. The clinical profile of patients was as follows - partial seizures 63.3%, generalized seizures- 37.7%, headache - 67%, vomiting in 19%, focal neurological deficit in 11% and a combination of symptoms in 70% cases. Contrast CT brain showed a solitary lesion in 18 (71.1%) and multiple lesions in the rest. To begin with CT/MRI lesions were transitional in 64%, inactive in 21% and mixed in 36%, All the children were seizure free after two years of treatment and follow up, with normal electroencephalography (EEG). During the course of follow-up CT scan brain, lesions disappeared in 69.4% of the cases and 29.6% of them got calcified,

**Conclusion:** Neurocysticercosis was the commonest cause of seizure disorder in children in this study. The commonest CT picture at presentation was a Solitary ring enhancing lesions (transitional stage) involving the parietal lobe. Partial/focal seizure was the most common type of seizure. Albendazole is effective in single as well as multiple ring enhancing lesions of neurocysticercosis. Praziquantel alone or in combination was not tried in this study.

Copyright © 2018, Om Prakash Singh et al. This is an open access article distributed under the Creative Commons Attribution License, which permits unrestricted use, distribution, and reproduction in any medium, provided the original work is properly cited.

Citation: Dr. Om Prakash Singh, Dr. Pushp Kant Tiwari, Dr. Singh, J.P. and Dr. Rishabh Singh, 2018. "Neurocysticercosis: A study of clinical profile from a services hospital in India", International Journal of Current Research, 10, (09), 73393-73398.

# **INTRODUCTION**

Neurocysticercosis is an helminthic infection of the central nervous system. It is caused by the larval stage i.e. (cysticercus) of the cestode Taenia solium, also known as the pork tapeworm. This causes substantial health and economic burden in the affected population (Garcia *et al.*, 2003). Neurocysticercosis is a public health problem with wide distribution in the world, especially in developing countries, and increasingly growing in developed countries, due to the high rates of immigration.

\**Corresponding author:* Dr. Singh, J.P., Associate Professor, Preventive and Social Medicine, Heritage Institute of Medical Sciences, NH- 2 bypass, GT road, Bhadwar, Varanasi – 211311 DOI: https://doi.org/10.24941/ijcr.32446.09.2018 It affects children as well as adults. Neurocysticercosis is endemic in India and most of the cases have been reported from South East Asia, Central and Latin American nations (Clinton White and Philip Fischer; Bhattacharjee and Biswas, 2011; Singhi *et al.*, 2000; Cuellar *et al.*, 1999; Antoniuk *et al.*, 2006). It is the commonest parasitic central nervous infection world-wide (Clinton White and Philip Fischer; Bhattacharjee and Biswas, 2011). Human beings acquire cysticercosis through faecaloral contamination with *T. solium* eggs or poor hygiene practices in food handling by tape-worm carriers. Seizures partial or generalized are the commonest clinical. Headache, vomiting and impaired vision are usually associated. It is the leading cause of morbidity. Presentation along with headache and impaired vision are common clinical presentations of NCC and leading causes of morbidity. Dementia, learning difficulties and changes in cognition are often secondary sequelae in humans with NCC (Garcia et al., 2003). The transmission of the infection has been reported from all continents. Neurocysticercosis ranks highest among CNS infections caused by this parasite worldwide and 29-35 % of epilepsies may be attributable to neurocysticercosis in these countries (Antoniuk et al., 2006 Medina and Degiorgio, 2002; Commission on tropical diseases of the international league against epilepsy, 1994; Caprio, 2002; Del Brutto et al., 1992; Flisser, 1994; Garcia and Del Brutto, 2003; Del Brutto, 2005; Garcia and Del Brutto, 2002; Sinha and Sharma, 2009; Sotelo et al., 2012). Infection is acquired by ingestion of gravid segments of the adult worm, called proglottids, either from the environment because of soil contamination of the food chain, or by infection following direct hand-to-mouth transfer. Once exposed to gastric acid and bile, infective oncospheres are released in the upper small intestines of the human host, penetrate the intestinal wall, and disseminate throughout the body, including the CNS (Del Brutto et al., 2001; Caprio et al., 1994; Kalra et al., 2009; Basu et al., 2007). In this study we have tried to assess the clinical features, diagnostic modalities available with special emphasis on imaging modalities, treatment modalities and its outcome and follow-up of pediatric neurocysticercosis cases. This study was conducted over a period of 5 years from Jul 2011 To Jul 2016. Cysticide treatment in neurocysticercosis has been controversial, because its efficacy is partial against vesicular and colloidal cystic forms in the face of the persistence of the parasite after a course of albendazole or praziquantel, the only two therapeutic options currently available.

#### **MATERIALS AND METHODS**

The study was carried out in the Department of Pediatrics at a services hospital in central India in children with seizure disorder in whom computed tomography brain scan had shown active or ring enhancing lesions or mixed lesions, All children outdoor and indoor having any combination of active, ring enhancing, or calcified were included in this study. The study period was from Jul 2011 to Jul 2016. The children along with their parents and witnesses were interviewed separately with the help of a predesigned questionnaire. All the parents and legal guardians of children enrolled for the study, confirmed participation freely and voluntarily. A separate questionnaire was prepared to interview every child, their parents and witnesses and followed. Written permission for the same was taken in writing from the parents. Permission was also obtained from the ethical committee of the institute. To begin with 26 children whose history, signs, symptoms, clinical examination and investigation confirmed them to be suffering from neurocysticercosis were selected for the study. After 2 years, only 21 children could be followed-up as the rest dropped out. We followed the diagnostic criteria by Del Brutto et al, in this study (Del Brutto et al., 2001; Caprio et al., 1994). According to this criteria, either one absolute criteria or a combination of 2 major, 2 minor and 1 epidemiologic criterion are necessary for the definitive diagnosis (Table-1). Probable diagnosis is made by 1 major plus 2 minor or 1 major plus 1 minor plus 1 epidemiologic criterions or 3 minor plus 1 epidemiologic criterion. The investigation carried out were CT/MRI, EEG, stool microscopy for ova, cysts or parasites, absolute eosinophil count, chest X-ray, Mantoux test, sputum and gastric lavage for acid fast bacilli were also performed to rule out tuberculosis, tubercular meningitis or tuberculoma, a very common differential diagnosis in India.

DCSF examination was not done in any of these cases. Immunological studies against cysticercus could be done only in three cases. Serological result was considered as diagnostic when the serum titer was ~1:160 (Singhi et al., 2000). MRI brain was done only in multiple lesion cases (06 in number) already detected by CT scan brain. Number of lesions were counted in CT scan and the disease activity was classified as active (appearance on CT as hypodense cyst without enhancement), transitional (appearance of a ring or nodular shadow with contrast enhancement) and inactive (calcified lesions) based on the viability of the parasite as proposed by Carpio et al. (2008) Patients with active, transitional or mixed cysts and seizure were treated with oral albendazole (15 mg/kg/day) in two divided doses for total duration of 28 days as definitive therapy for active and transitional cysts (Garcia et al., 2003; Kalra, 2009). All patients who were started on albendazole therapy, irrespective of any features of raised intracranial tension (ICT) were given oral Prednisolone (1 mg/kg/dose with the maximum dose of 50 mg/day) 48 hours before starting albendazole therapy as seizure could be precipitated by the introduction of albendazole because of inflammatory reaction by the breakdown of cysts (Garcia et al., 2003). Prednisolone was continued for a total period of 07 days, i.e., two days before and five days after the start of albendazole therapy. The drugs used for the control of seizure were midazolam, carbmezapine and phenytoin in appropriate doses. Once the patient's condition was stabilized, they were placed on oral carbmezapine (15-30 mg/kg), which was continued for 2 yrs or more. In children with recurrent seizures, persistent lesions and in seizure-free patients with calcification of cysts, carbmezapine was continued for a longer period. Out of this, eight children required multiple courses of albendazole of 28 days each, as the symptoms persisted in the form of vomiting, headache seizures and appearance of new lesions on CT/MRI. Follow up protocol was in the form of regular clinical evaluation, repeat CT scan at intervals of 06 weeks, 03 months, 06 months and 24 months along with, EEG during first diagnosis and after 24 months. This was a prospective observational study. Permission from the parents and institutional ethical committee was obtained. When the size of lesions regressed by > 50% of the original size, it was considered as regression/reduction on CT scan. Persistence of lesions was defined as no reduction in number and size < 50%of the original (Basu et al., 2007). This was evaluated along with clinical presentation, investigation findings, response to therapy and follow- up.

### RESULTS

Out of the total 26 patients 5 dropped out at different stages of the study. The youngest child was 5 years old. Nine children belonged to 10-12 years old age group. Children who required repeated dosage of albendazole and ivermectin were all > 13vrs old. Among the 21 patients who completed the study the mean age of onset of symptoms was 8.4 years with a range of 4-15 years. 15 patients were female while 11 were male. All of these children were from a rural background and the parents were defense forces personal. 19 were pure vegetarians and the rest were non-vegetarians, but none of them never consumed pork at any stage. Three children hailed from North-Eastern part of India. Incidentally two parents were in charge of the butchery (animal slaughter house). Amongst these 26 patients seizure was the most common presentation at the onset except in one in whom the seizure started after one course of albendazole therapy on day 29 of treatment.

Absolute criteria	Major criteria	Minor criteria	Epidemiologic criteria
<ul> <li>Histological demonstration of the parasite from biopsy of brain or spinal cord lesion</li> <li>Cystic lesions with scolex on CT or MRI</li> </ul>	•Lesions highly suggestive of NCC on neuroimaging* •Positive serum EITB for detection of anti-cysticercus antibodies	<ul> <li>Lesions compatible with NCC on neuroimaging#</li> <li>Clinical manifestations suggestive of NCC<sup>†</sup></li> </ul>	<ul> <li>Evidence of household contac with Taenea Solium infection.</li> <li>Individual coming from living in an endemic area.</li> </ul>
• Direct visualization of sub retinal parasite by fundoscopy	•Resolution of cysts after antiparasitic therapy	Positive CSF-ELISA for detection of anti cysticercus antibodies or cysticercus antigens	• History of travel to an endemic area.
	•Spontaneous resolution of small single enhancing lesions	Cysticercosis outside the CNS	

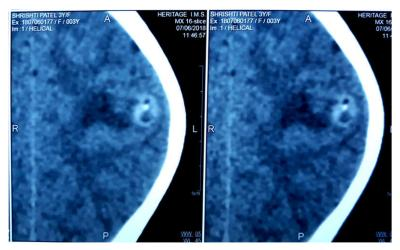

Figure 1A.

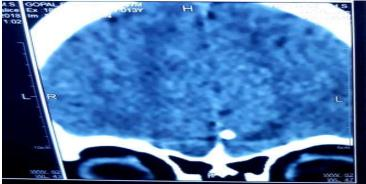

Figure 1B.

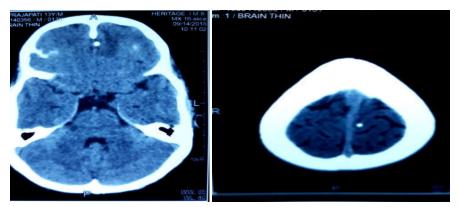



Figure 1. A to D -Contrast-enhanced axial section showing a single, small (<20 mm), hypodensity lesion with (A) ring and (B) disc enhancement, termed as single small enhancing computed tomographic lesion (SSECTL) representing a degenerating cyst with associated mild-to-moderate perilesional edema and bright, hyperdense, eccentric scolex pathognomonic for NCC. (C)(D) Small calcified nodule with mild perilesional edema

#### Table-1-Revised Diagnostic Criteria for Neurocysticercosis (Del Brutto et al.)

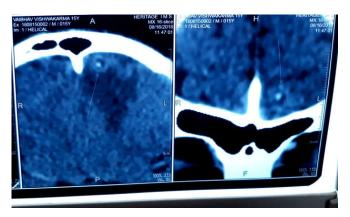

Figure 2A. Single, small, contrast enhancing CT lesion: ring with scolex and perilesional oedema

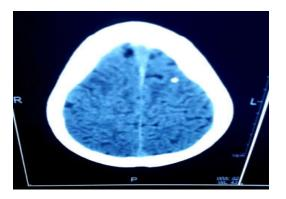

Figure 2B. A single, small, contrast enhancing CT lesion: disc

Simple partial seizure was seen in 63.33% of cases at presentation, complex partial seizure in 37.77% (Table-2). Two children presented with status epilepticus additionally. Symptoms of raised intracranial tension like headache with or without vomiting was there in many of the cases at initial presentation. Neuropsychiatric disturbances in the form of violent behavior and irrelevant talking was observed in two children. In children who dropped out, the CT scan brain revealed active lesion in three patients, transitional lesion in 02 cases. Total 26 lesions were detected from CT scan at the presentation, fourteen of which were noted in the parietal lobe, five each in the frontal lobe and temporal lobe and one in the occipital lobe. Five of them never turned up at six weeks of follow-up, rest all came for follow up regularly. Out of the 21 patients who attended after 6 weeks nine had persistence of symptoms and increase in the number of lesions. They were subjected to repeat courses of albendazole (three cycles of 28 days each). Reassessment was done with repeat MRI where five patients responded but four patients showed new lesions. Out of the 21 patients who completed the study 71% patients showed solitary lesion while the rest revealed multiple (>2) lesions at different stages of development in the CT scan brain (Table 3). Amongst the solitary lesions parietal lobe was the most common site of involvement, followed by frontal and temporal lobes. Eleven children had multiple lesions in the CT brain. Parietal lobe was the commonest to be involved. Transitional stage lesion was the most common CT finding comprising most of the cases, presenting as ring enhancing lesions. There were few inactive lesions also. Five of these cases revealed "starry sky" appearance and one had ventricular involvement. 11 cases revealed the presence of scolex in the form of eccentric nodules, 15 cases revealed perilesional edema on CT/MRI at presentation. Stool microscopy revealed the presence of ova in 09 cases.

Table 2. Clinical Profile of 26	patients completing the study
---------------------------------	-------------------------------

Symptoms at presentation	Total number =26 . (F-16, M-09)
Simple partial seizure	16(63.33%)
Complex partial seizure	03(34.61%)
Headache	17(67%)
Vomiting	05(19%)
Neuropsychiatric presentation	3(13.33%)
Cranial nerve palsy	3(13.33%)
Fundal edema	5(19%)

Table 3. Lesions, site, Type, nature, EEG changes

Lesion(number, location ,type) EEG changes	Absolute number and
	percentage in each case
Type of lesion	26
Single	18
multiple	08
Site of lesion	
Frontal	05
Parietal	14
Temporal,	05
Occipital	01
Mixed	11
Nature of lesions	
Active	17
Transitional	06
Inactive	05
EEG	
Type of abnormality	
Epileptic discharges	09
Nonspecific background discharges	17
Absolute eosinophil count(V><500/cu mm	11
Stool microscopy	09

Raised peripheral blood eosinophil count was observed in around 11 cases. At sixteen weeks of follow-up seizures disappeared in most cases and were seizure free till the end of 24 months. To begin with all children presented with headache with or without vomiting, after 6 months of follow up, headache was present in only three cases. This also resolved after 2 years. three cases had focal neurodeficit in the form of sixth cranial nerve paresis. At the end of two years of follow up this also recovered. Only three children had abnormal behavior in the form of violent attitude, irrelevant talking and forgetfulness and poor performance at school, but at the end of mean of 2 year they also recovered completely. At 2 years on follow up calcification was noted only in 25% of cases and lesions disappeared in rest of cases.

### DISCUSSION

India is endemic for pediatric neurocysticercosis and it is the commonest cause of seizures in children. The neurocysticercosis presents with seizures without any neurological deficit, with ring enhancing brain CT/MRI lesion of less than 2 cm. Commonly this disease is acquired by ingestion of undercooked meat (pork, beef),but pure vegetarians can also get infected by consuming food and water contaminated with eggs or by autoinfection or fecal oral route. Differentiation from tuberculoma can be made if CT brain enhancing lesion is > 20 mm diameter, the wall thickness >2mm, and midline shift if any, absence of white dot like scolices, and if there is lack of spontaneous resolution. The absence of permanent focal neurodeficit strongly supports the diagnosis of neurocysticercosis (Kalra, 2009; Sinha and Sharma, 2009). Partial seizure was the commonest presentation in our study unlike most other literatures worldwide. (Sinha S, Sharma, 2009; Singhi, 2004; Morales et al., 2000; Garcia et al., 2000; Gauchan et al., 2011).

However, one study from Western Nepal recorded almost 30% incidence of partial seizures at presentation (Singhi, 2004). Interestingly two large case series published very recently from Nepal and India cited incidences of generalized seizure at presentation 52% and 65% respectively (34,35). Incidences of status epilepticus or convulsive crisis were less than 6% in our observation, but Cuéllar et al. and Terraza et al, reported high incidences of convulsive crisis (Kalra, 2009; Morales et al., 2000). Headache and vomiting were observed in 19 % and 11% in our study group. Singhi et al recorded almost 33% incidences of headache and vomiting (Kalra, 2009). Kalra and Sethi cited 44% incidences of headache because of raised intracranial tensions (Kalra, 2009). Since many of our patients had multitude of symptoms at the beginning and in many patients multiple stages of the cysts coexisted it was not possible to find any particular stage specific symptoms except the fact that seizure was the most common presentation during transitional stages of the cyst and persistent headache was common in children with calcified cyst. We found slight female preponderance with female: male ratio of 1.3:1.

Higher female predominance was observed from one article in Chicago and also from a small observation by Morgado et al. 1994 (Kalra, 2009) Youngest patient in our series was 04 year old. Cuéllar et al, found a large number of cases of below 4 year age. Incidence of a single ring enhancing lesion on imaging was almost 71% in our study consistent with most of the other major studies (50-80%) (Kalra and Sethi, 1992; Morgado et al., 1994; Carpio, 2002). However, a study from Western Nepal recorded only 41% solitary lesions (Prasad et al., 2012). Cyst morphology/stage and number did not correlate with different patterns of clinical presentations. Parietal lobe was the overwhelmingly common site in our series (74% involvement), like the western Nepalese study. Probably cysticercus larva have a tendency to involve middle cerebral artery and its branches so parietal lobe involvement is common (Carpio, 2002).

Only one of our cases showed extra-parenchymal lesion with involvement. Antoniuk et al. and Singhi and Singhi also observed that extraparenchymal neurocysticercosis was rare in pediatric age group (Morales et al., 2000; Morgado et al., 1994). However, Basu et al. showed more than 20% extraparenchymal involvement. Use of multiple cycles of albendazole or even higher dosage 25 mg/kg is a established fact in treatment of neurocysticercosis. After 2 years, nearly 81% of the lesions disappeared and 19% lesions healed by calcification in our study. Basu et al, who recorded almost 70% disappearance and 7% calcification of the lesions after 12 months (Prasad et al., 2012). Another large series from India noted complete disappearance in more than 90% of solitary lesions (Bhattacharjee and Biswas, 2011). There was no permanent neurodeficit or behavioral abnormality and had recurrence of seizures. Similar excellent outcome has been shown by by other large studies on pediatric neurocysticercosis (Kalra, 2009; Singhi, 2011; Prasad et al., 2012). Singhi et al found multiple lesions, persistence of lesions, calcification and extra-parenchymal forms of cysts to be associated with recurrence of the seizures (Cruz et al., 1995). There is growing evidence that so-called "inactive" form i.e. calcification can cause many symptoms like headache or seizure (Kaur et al., 2010). Indian Academy of Pediatrics recommends at least 12-18 months of therapy for convulsion (Morgado et al., 1994).

Some authors also advocate continuation of anticonvulsants until the resolution of lesions. However, if seizures are recurrent or associated with calcified lesions treatment should be continued for 2-3 years before any attempt to wean from anticonvulsants. Carbamazepine and phenytoin are the commonly used anticonvulsants. Albendazole in the treatment of pediatric neurocysticercosis in the context of resolution of active or transitional cysts and better clinical progress is a controversial subject. There are proponents of no albendazole therapy, short course therapy (7 days) and 28 days course of full dose albendazole therapy (Singhi, 2004; Prasad et al., 2012 Morgado et al., 1994; Del Brutto, 2013). However, Albendazole or other anticysticercal drugs are contraindicated for spinal and ocular involvement as drug induced inflammation may result in irreversible damage to the respective organs. Ivermectin is the new promising drug in the management of neurocysticercosis.

#### Conclusion

Children in the age group of 10 to 12 years are the commonest victims of pediatric neurocysticercosis and it is the commonest cause of seizure disorder in them. As is evidenced in this study Localized or focal seizure is the most common variety of seizure at presentation followed by generalized seizure. Transitional type is the most common variety of the cyst to be discovered at CT scan. Parietal lobe is the most common location of cyst on CT scan. Transitional cyst commonly appears as ring enhancing lesion with or without perilesional edema. Solitary cyst is much more common than multiple cysts with not a single case of extraparenchymal type of lesion found in our study. Calcification of the cyst is the commonest mode of healing followed by spontaneous resolution after a mean duration of 2 years of follow-up. Prognosis is excellent as almost 80% had complete disappearance of seizure after 2 years of follow-up. None of the children had any features of neurodeficit at the end of 2 years. The commonest CT picture at presentation was a Solitary ring enhancing lesions (transitional stage) involving the parietal lobe. Partial/focal seizure was the most common type of seizure. Albendazole is effective in single as well as multiple ring enhancing lesions of neurocysticercosis.

# REFERENCES

- Antoniuk S, Bruck I, Santos LH, Souza LP, Fugimura S, 2006. Neurocysticercosis in children. Clinical study and follow up of 112 patients. *Rev Neurol.*, 42 Suppl -3;97-101
- Basu S, Ramchandran U, Thapliyal A. 2007. Clinical profile and outcome of Paediatric Neurocysticercosis: A study from Western Nepal. *J Pediatr Neurol.*, 5:45-52.
- Bhattacharjee S, Biswas P. 2011. Childhood seizure-A case of neurocysticercosis involving left parietal lobe. *Turk Norolji Dergisi.*, 17;167-70.
- Caprio A, Placencia M, Santillan F, Escobar A. 1994. A proposal for classification of neurocysticercosis. *Can J Neurol Sci.*, 21;43-7.
- Caprio A. 2002. Neurocysticercosis ; an update; *Lancet Infect Dis.*, 2(12);751-762
- Carpio A. 2002. Neurocysticercosis: An update. *Lancet Infect Dis.*, 2:751-62.
- Clinton White Jr, A. and Philip, R. Fischer R. Cysticercosis, in Kliegman RM. Jenson HB, Behrman RE. Stanton BF, editors Nelson Textbook of Pediatrics, Philadelphia; Saunders Elsevier;20th edition p.1751-3

- Commission on tropical diseases of the international league against epilepsy. Relationship between epilepsy and tropical diseases; Epilepsia, 1994;35(1)89--93
- Cruz ME, Cruz I, Preux PM, Schantz P, Dumas M. 1995. Headache and cysticercosis in Ecuador, South America. *Headache.*, 35:93-7.
- Cuellar R, Molinero M, Ramirez F, Vallejo V. 1999. Clinical findings in active cerebral neurocysticercosis in Pediatrics. *Rev Neurology*, 29;334-7
- Del Brutto OH, Rajshekhar V, White AC Jr, Tsang VC, Nash TE, Takayanagui OM, *et al.* 2001. Proposed Diagnostic Criteria for Neurocysticercosis, *Neurology*, 57;177-83.
- Del Brutto OH, Santibanez R, Noboa CA, Aguirre R, Diaz E, Alarcon TA. 1992. Epilepsy due to neurocysticercosis analysis of 203 patients, *Neurology*, 42 (2) 389-392
- Del Brutto OH. 2005. Neurocysticercosis ;updating in diagnosis and treatment. *Neurologia*, 20980;412-418
- Del Brutto OH. 2013. Neurocysticercosis: New thoughts on controversial issues. *Curr Opin Neurol.*, 26:289-94.
- Flisser A. 1994. Taeniasis and cysticercosis due to Taenia Solium. *Prog clin parasitol*, 4;77-116
- Garcia H.H. Gonzalez A.E., Evans C.A.W., Gilman R.H. 2003. Cysticercosis working group, Tenia Solium cysticercosis. *Lancet*, 362:547-556
- Garcia HH, Del Brutto OH. 2000. Taenia Solium cysticercosis. Infect Dis Clin North Amer., 14(1);97-119.
- Garcia HH, Del Brutto OH. 2003. Imaging findings in Neurocysticercosis. *Acta Tropica.*, 87 (1);71-78
- Gauchan E, Malla T, Basnet S, Rao KS. 2011. Variability of presentations and CT-scan findings in children with neurocysticercosis. *Kathmandu Univ Med J (KUMJ)*, 9:17-21
- Kalra V, Sethi A. 1992. Childhood neurocysticercosis -Epidemiology, diagnosis and course. Acta Paediatr Jpn., 34:365-70.
- Kalra V. 2009. Central nervous system. In: Ghai OP, editor. Ghai Essential Paediatrics. New Delhi: CBS Publishers; p. 546-7.
- Kalra V. 2009. Neurocysticercosis. In: Parthasarathy A, Menon PS, Agarwal RK, Choudhury P, Thacker CN, Ugra D, *et al.*, editors. IAP Textbook of Paediatrics. New Delhi: Jaypee Brothers Medical Publishers, p. 469-70.
- Kalra V. 2009. Neurocysticercosis. In: Parthasarathy A, Menon PS, Agarwal RK, Choudhury P, Thacker CN, Ugra D, et al., editors. IAP Textbook of Paediatrics. New Delhi: Jaypee Brothers Medical Publishers, p. 469-70.
- Kaur P, Dhiman P, Dhawan N, Nijhawan R, Pandit S. 2010. Comparison of 1 week versus 4 weeks of albendazole

therapy in single small enhancing computed tomography lesion. *Neurol India*, 58:560-4.

- Medina MD, Degiorgio CM. 2002. Introduction to neurocysticercosis, a worldwide epidemic, *Neurosurg Focus*, 12(6);1
- Mishra D. 2007. Cysticercosis headache: An important differential of childhood headache disorder in endemic countries. *Headache.*, 47:301-2.
- Morales NM, Agapejev S, Morales RR, Padula NA, Lima MM. 2000. Clinical aspects of neurocysticercosis in children. *Pediatr Neurol.*, 22:287-91.
- Morgado C, Gomes LB, de Campos JG. 1994. Neurocysticercosis. An imaging analysis of 35 cases. *Acta Med Port.*, 7:269-75
- Prasad R, Anil, Mishra OP, Mishra SP, Upadhyay RS, Singh TB. 2012. Oxidative stress in children with neurocysticercosis. *Pediatr Infect Dis J.*, 31:1012-5.
- Rosenfeld EA, Byrd SE, Shulman ST. 1996. Neurocysticercosis among children in Chicago. *Clin Inf Dis.*, 23;262-8'
- Singhi P, Ray M, Singhi S, Khandelwal N. 2000. Clinical spectrum of 500 children with neurocysticercosis and response to albendazole therapy. *J. Child Neurology*, 15;207-13.
- Singhi P, Singhi S. 2004. Neurocysticercosis in children. J Child Neurol., 19:482-92.
- Singhi P. 2011. Neurocysticercosis. *Ther Adv Neurol Disord.*, 4:67-81
- Sinha S, Sharma BS. 2009. Neurocysticercosis a review of current status and management. J Clin Neurosciences., 16 (7;867-876.
- Sotelo J, Dell Brutto OH, 2002. Review of Neurocysticercosis. *Neurosurg Focus*, 12(6);e1
- Talukdar B, Saxena A, Popli VK, Choudhury V. 2002. Neurocysticercosis in children: Clinical characteristics and outcome. *Ann Trop Paediatr.*, 22:333-9.
- Terraza S, Pujol T, Gascón J, Corachán M. 2001. Neurocysticercosis: An imported disease?. *Med Clin (Barc).*, 116:261-3.
- White AC Jr, Weller PF. 2008. Cestodes. In: Kasper DL, Fauci AS, Longo DL, Braunwald E, Hauser SL, Jameson JL, *et al.*, editors. Harrison's Principles of Internal Medicine. New York: McGraw Hill, p. 1337-8.

\*\*\*\*\*\*