

INTERNATIONAL JOURNAL OF CURRENT RESEARCH

International Journal of Current Research Vol. 12, Issue, 08, pp.13021-13023, August, 2020

DOI: https://doi.org/10.24941/ijcr.39428.08.2020

RESEARCH ARTICLE

AN UNCOMMON CASE OF TWIN RETROPERITONEAL LUMPS: A CASE REPORT

Dr. Suman De^{1,*}, Dr. Asis Saha² and Dr. Prasenjit Das³

¹Senior Resident, Department of General Surgery, Rampurhat Govt. Medical College & Hospital, Rampurhat, Birbhum

²Associate Professor, Department of General Surgery, Nilratan Sircar Medical College & Hospital, Kolkata ³RMO-cum-clinical tutor, Department of General Surgery, Nilratan Sircar Medical College & Hospital, Kolkata

ARTICLE INFO

Article History:

Received 10th May, 2020 Received in revised form 21st June, 2020 Accepted 20th July, 2020 Published online 30th August, 2020

Key Words:

Retroperitoneal Tumors, Neurofibromas, Nerve sheath tumours, Laparotomy.

ABSTRACT

A retroperitoneal tumors is uncommon and neurofibromas still rarer. Solitary neurofibromas are frequently detected in the skin, appendix, stomach and jejunum. However, it has rarely been reported as occurring in the retroperiton eum. Most NST's are small solitary and benign and rarely exceed 6 cm in diameter. Symptoms do not appear until they have attained gigantic dimension or start compressing surrounding structure. A 17yr old male patient presented with a painless lump in the left lumbar region for last 6 months. A lump is palpable in the left lumbar region of about (10x8) cm. The lump is retroperitoneal in type and not mobile. Another lump of about (5x3) cm is palpable in the left hypochondriac region. This lump is also not mobile and retroperitoneal in type. Laparotomy followed by Excision of the lumps done. Histopathology shows Neurofibroma; diffuse type.

Copyright © 2020, Suman De et al. This is an open access article distributed under the Creative Commons Attribution License, which permits unrestricted use, distribution, and reproduction in any medium, provided the original work is properly cited.

Citation: Dr. Suman De, Dr. Asis Saha and Dr. Praxnjit Das 2020. "An uncommon case of twin retroperitoneal lumps: a case report", International Journal of Current Research, 12, (08), 13021-13023.

INTRODUCTION

Nerve sheath tumours (NST) are a subclass of soft tissue neoplasms that include benign and malignant schwannomas and neurofibromas. There are two types of neurofibromas, localized and diffuse; the latter is associated with von Recklinghausen disease and always occurs together with skin neuro fibromas. Presentation as retroperitone al tumors is uncommon and neuro fibromas still rarer. neuro fibromas are frequently detected in the skin, appendix, stomach and jejunum (Rutgeerts et al., 1981). However, it has rarely been reported as occurring in the retroperitoneum (Ladouce, 1978; Takahashi, 1977). Most NST's are small solitary and benign and rarely exceed 6 cm in diameter (Stout, 1935). Symptoms do not appear until they have attained gigantic dimension or start compressing surrounding structure.

CASE REPORT

HISTORY: A 17 yr old Indian male patient presented with a lump in the left lumbar region for last 6 months.

*Corresponding author: Dr. Suman De,

Seni or Resident, Department of General Surgery, Ramputhat Govt. Medical College & Hospital, Rampurhat, Birbhum.

The lump is insidious in onset, gradually increasing in size and now reached to a size of about (8x6) cm. There is no history of any pain abdomen or urin ary symptoms. There is no history of any systemic symptoms and fever. Family history was negative for Von Recklinghaus en's disease. His medical history did not reveal any diseases. There is no history of any addiction or allergy.

PHYSICAL EXAMINATION: General survey is essentially normal. On local examination of abdomen, on inspection, the shape of the abdomen is normal. The umbilicus is in the midline and inverted. All quadrants of abdomen are moving simultaneously with respiration. All hemia sites are normal along with the external genitalia. On palpation, a lump is palpable in the left lumbar region of about (10x8) cm., globular in shape, smooth surface, hard in consistency, ill defined margin, not moving with respiration and the lump disappears with head/leg raising. Another lump of about (5x3) cm. is palpable in the left hypochondrium with similar characteristics. Liver and spleen are not palpable. The abdomen is tympanitic on percussion. All systemic examination is normal.

INVESTIGATIONS: Ultrasonography reveals, two well defined heterogenously hypoechoic mass lesion measuring about (80x69) mm and (47x46)mm found in left side of upper retroperitoneum.

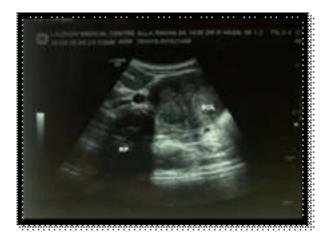

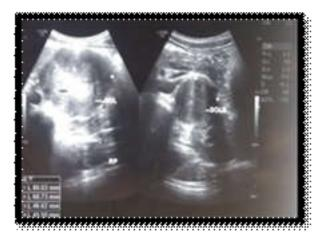

Image 1. Ultraso nog raphic feature of retroperito neal SOLs

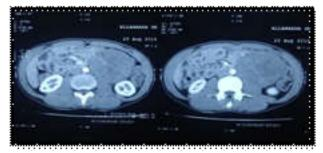

Image 2: CECT plates showing SOLs (Space Occupying Lesions)

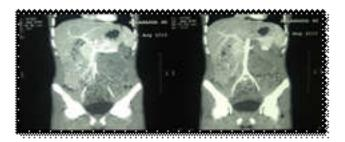

Image 3: CT Angio plates

The superior one is seen posterior to left renal vessels. On doppler lesions show internal flow. Contrast Enhanced CT (CECT) Scan of abdomen shows, heterogeneously enhancing retroperitoneal mass lesions on left side with indistinct fat planes with adjacent posterior diaphragm (upper mass) and left psoas muscle (lower mass) with mass effects and left mild hydroureteronephrosis. No evidence of calcification or fat seen within the lesions.

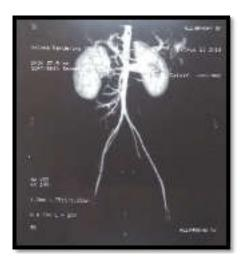

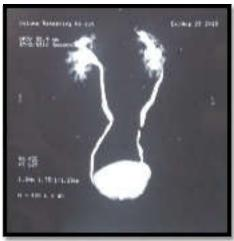

Image 4: CT Urogram Plates



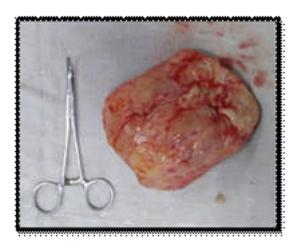

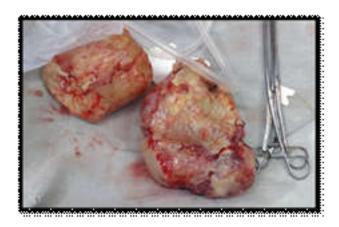

Image 5: Resected retroperitoneal SOLs

PROCEDURE: At the intra-abdominal exploration, the lesion appeared displace the left kidney, the abdominal aorta and the left ureter. These structures were identified and preserved after a sharp dissection. The specimen was extracted with en-bloc resection.

HISTOPATHOLOGY: Section shows an ill defined poorly circumscribed tumor mainly composed of fascicles, bundles of spindle nerve fibres having wavy nuclei, fine chromatin and inconspicuous nucleoli. Pleomorphism and mitotic activities not found. The tumors are in filtrated with mixed in flammatory cells.

Suggestive of Neurofibroma; diffuse type.

DISCUSSION

Nerve sheath tumours contribute about 4% of retroperitoneal tumors⁽⁵⁾. Paraaortic–Pararenal Neurofibroma is an exceedingly rare tumour location (Kostakopoulos, 2003). Diagnosis of a retroperitoneal neurofibroma is difficult to establish preoperatively as neuroimaging is not specific. Complete surgical excision is the treatment of choice for retroperitoneal nerve sheath tumors. Residual disease might lead to recurrence of tumor and its symptoms or malignant transformation (Hurley, 1994). Recurrence rate in wide excision of tumor is 11.7% as compared to 72% in only margin excision (Bose, 1979).

Conclusion

Retroperitoneal neuro fibroma is a histopathological diagnosis. Because of its varied imaging appearance, interpretation of imaging results is often difficult. Differentiating between benign and malignant disease radiologically too is difficult. It is imperative that extensive surgery for a benign disease is avoided and radical surgery for a malignant disease is undertaken.

Conflict of interest: None

Consent: Written informed consent was obtained from the patient for publication of this case report and accompanying images

REFERENCES

Rutgeerts P, Hendrickx H, Geboes K, et al:Involvement of the upper digestive tract by systemic neurofibromatosis. Gastrointest Endosc 1981;27:22–25

Ladouce P, Ravisse P, Triquet J, et al: Neurinoma isole du pancreas. A propos d'une observation. J Chir (Paris) 1978;115: 285–288

Takahashi M, Nakata H, Tokunage M, et al: Angiographic findings of primary retroperitoneal tumors. Rinsho Hoshasen 1977;22:1281–1287

Stout AP: The peripheral manifestations of the specific nerve sheath tumor (neurilemmoma). Am J cancer 1935; 24:751.

Van Roggen JF, Hogendoorn PC. Soft tissue tumours of the retroperitoneum. Sarcoma 2000; 4:17-26.

Kostakopoulos A, Chorti M, Protogerou V and Kokkinou S (2003) Solitary neurofibroma of kidney: clinical, histological and chromosomal appearance *Int Urol Nephrol* **35** 11–3 PMID: 14620275 DOI: 10.1023/A:1025943827621

Hurley L, Smith J, Larsen C, Silvennan M. Multiple retroperitoneal schwannomas: Case report and review of the literature. J Urol 151:413-6, 1994.

Bose B. Primary malignant retroperitoneal tumors: analysis of 30 cases. Cancer J Surg 22(3): 215-20, 1979.
