

Available online at http://www.journalcra.com

International Journal of Current Research Vol. 7, Issue, 01, pp.11985-11988, January, 2015 INTERNATIONAL JOURNAL OF CURRENT RESEARCH

# **CASE STUDY**

## NADKARNI'S SLEEVE EXCISION ANASTOMOSIS FOR PELVIC ORGAN PROLAPSE DUE TO CERVICAL ELONGATION

#### \*Shalini Mahana Valecha and Divija Dhingra

Department of Obstetrics and Gynaecology, Employees State Insurance Post Graduate Institute of Medical Sciences and Research and Model Hospital, Andheri East Mumbai

ARTICLE INFO	ABSTRACT
Article History: Received 04 <sup>th</sup> October, 2014 Received in revised form 15 <sup>th</sup> November, 2014 Accepted 08 <sup>th</sup> December, 2014 Published online 31 <sup>st</sup> January, 2015 Key words	Genital prolapse is a disorder of pelvic support and is one of the most frequent disorders encountered in our gynaecological practice. Our social and cultural background predisposes to this condition to occur at an age which is reported to be earlier than any other part of the world. It is fairly common to see a long cervix in a young nullipara without uterine prolapse. The treatment of cervical elongation is a challenge in case of nulliparous woman in whom fertility is to be preserved. Nadkarni's sleeve excision anastomosis is a newer technique beneficial to the young woman interested in preserving fertility and whose prolapse is due to a long cervix extruding out of the introitus.
Cervical elongation, prolapse, fertility, Nadkarni's sleeve excision anastomosis	introttus.

Copyright © 2015 Shalini Mahana Valecha and Divija Dhingra. This is an open access article distributed under the Creative Commons Attribution License, which permits unrestricted use, distribution, and reproduction in any medium, provided the original work is properly cited.

## **INTRODUCTION**

The length of the uterine cervix is a widely-studied characteristic in Obstetric and Gynaecology. There is a commonly-held opinion that pelvic organ prolapse (POP) is associated with cervical elongation (Rogers et al., 2003). Elongation of the cervix, may or may not be associated with utero-vaginal prolapse. In keeping with the basic principles of surgery, the procedure for treatment of cervical elongation should involve an attempt to recreate the normal anatomy, to narrow the calibre of an enlarged vagina, if present, and to strengthen the support structures. It is obligatory, that the surgery being performed preserves future fertility in case of young patients (de Boer et al., 2009). Modern women, are keen on retaining their uteri, even after completing their families, and this novel procedure may be offered to them. Nadkarni's sleeve excision anastomosis is a lesser known, newer technique. The patient suited to receive this surgery, is the one ,who complains of something coming out PV, is young, interested in preserving fertility and whose prolapse is due to a long cervix extruding out of the introitus. The vaginal walls are, typically, not prolapsing, as they are well supported by taut Mackenrodt's and uterosacrals. This unusual procedure, entirely different in concept from the better known, Fothergill's -Manchester operation, requires some learning, but if performed by an expert and skillful surgeon, can be the procedure of choice for young prolapsed nulliparas.

We present, here, a case of a nulliparous lady, with third degree prolapse due to an elongated cervix. As she satisfied all the criteria for the procedure, we treated her with Nadkarni's sleeve excision anastomosis. Sacrospinous colpopexy, was done additionally, to elevate the vaginal fornix and fix it to the ligament as a prophylaxis against future vaginal descent.

#### **CASE REPORT**

Our patient, 22 years old, Para0Abortion3 (P0A3) complained of something coming out per-vaginum, low backache, vaginal pain, sexual difficulty since one and half year. Menstrual cycles, bowel, bladder function were normal. On speculum examination, cervix was protruding out ot the vagina and cervical elongation was substantial. Uterus was well-supported and there was no vaginal prolapse. Per-vaginal exam showed normal sized uterus, both fornices free, and taut Mackenrodt's and uterosacral ligaments. Pap-smear was suggestive of inflammation which responded to anti-microbials. Abdomino-pelvic ultrasound was unremarkable. Patient wanted to get relief of symptoms with preservation of her fertility.In keeping with her specific requirenments and looking to the physical findings, we opted to perform 'Nadkarni's sleeve excision anastomosis' procedure after, thoroughly discussing the same with her. At the start of the procedure, utero-cervical length (UCL) was measured at an enormous three and half inches. The segment of cervix ear-marked for excision, was delineated using surgical marker ink. Cervix was dilated to 11mm. After exposure of vesico-cervical space, blunt dissection was used to free the ear-marked segment of cervix

<sup>\*</sup>Corresponding author: Shalini Mahana Valecha,

Department of Obstetrics and Gynaecology, Employees State Insurance Post Graduate Institute of Medical Sciences and Research and Model Hospital, Andheri East Mumbai.

from any fascia. A clean denuded segment of cervix was thus exposed.

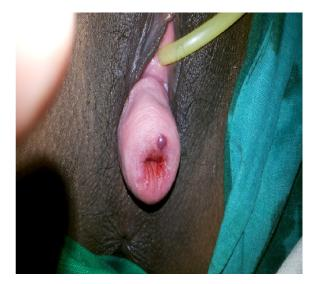

Figure A. Pre-op POP with elongated Cervix well out of introitus

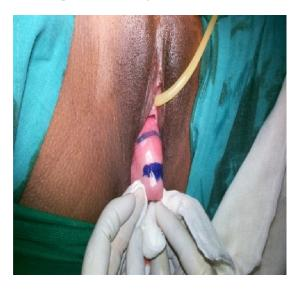

Figure B. Sleeve of cervix demarcated for excision

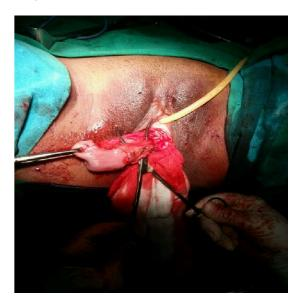

Figure C. Para-cervical fascial tissue containing neurovascular bundle isolated, dissected and preserved

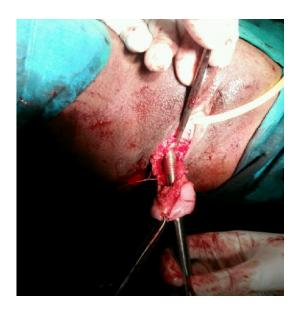

Figure D. Sleeve excision done with cervical dilator in situ

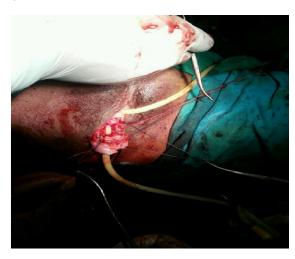

Figure E. Anastomosis completed with Foley's in cervical canal

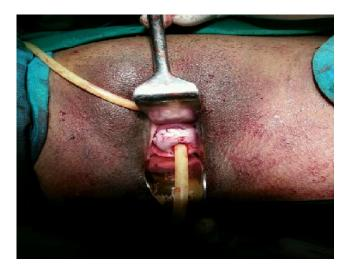

Figure F. Cervix placed high up in the vaginal with foley's ensuring cervical patency

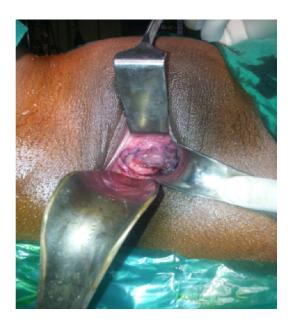

Figure G. Status of cervix at the time of discharge, cervix completely high up, External os intact

The lateral pillars, containing the main vascular supply of the cervix, were carefully lifted off the cervix and meticulously preserved. As distal cervix will be preserved, adequate blood supply must be retained. Before proceeding for sleeve excision, both descending cervical were ligated, to minimize haemorrhage from the cervical stumps. The sleeve of cervix was then excised keeping the 11 no. dilator in place. Anastomosis of distal stump with proximal uterine segment was completed using 5-6 absorbable sutures. Foley's catheter was passed across the newly formed cervical canal to ensure it's patency and kept for 5 days. The space lateral to the enterocoele sac was used to enter the para-rectal area, sacrospinous ligament approached and two absorbable sutures used to anchor the vault to it. The technique has been described by us in publications (Shalini Mahana et al., 2014) Fibrin sealant, Tisseel (Baxter, VH) was introduced by spray technique to ensure hemostasis. It also acts as a tissue glue and promotes wound healing. The procedure took 45 minutes and blood loss was around 50cc. Patient was discharged on Day 6. Patient remained comfortable post-operatively. She was highly satisfied with the procedure.

## DISCUSSION

The normal length of the cervix is about 2.5cm. The vaginal and the supravaginal parts are of equal length. The elongation may affect either part of the cervix. Due to antiflexion or retroflexion, the long axis of the cervix is rarely the same as the long axis of the body of the uterus (**De Lancey J, Richardson**, **2010**). Elongation of the supravaginal part is commonly associated with the uterine prolapse. Infra-vaginal elongation tends to be congenital in origin. The supravaginal part becomes elongated due to the strain imposed by the pull of the cardinal ligaments to keep the cervix in position, whereas the weight of the uterus makes it fall through the vaginal axis (**Maher et al.**, **2010**). Some women may have no symptoms of a prolapsed cervix, especially if it is minor. If symptoms do occur, they may include a feeling of pressure in the vagina, pain during sex, problems urinating or backache. Women with severe cases may also feel or see the uterine tissue coming out of the vaginal opening. In less severe cases, this may include lifestyle changes such as Kegel exercises to help strengthen the weakened pelvic muscles or weight loss to reduce the strain on the muscles. A vaginal pessary, a device inserted into the vagina to help hold the cervix and uterus in place, may also be recommended (Hagen *et al.*, 2008). When these more conservative treatments don't work or the prolapsed cervix is severe, surgery to repair the weakened muscles is recommended. This is quite challenging in those women who want to preserve their uterus and more so, in those young patients who want to conceive.

The Manchester Fothergill procedure is fertility-sparing surgical approach to treatment of pelvic organ prolapsed (**Christine C. Skiadas** *et al.*, 2006). However, this operation involves near-complete amputation of the cervix, leaving behind a small stump that is prone to dysfunction, therefore defeating the very purpose of surgery. The incidence of spontaneous miscarriages, cervical dystocia, cervical tears, incomplete rupture of uterus and secondary infertility is increased. Further, pregnancies that do occur are associated with high chances of operative delivery and caesarean sections (**Tipton and Atkin, 1970**).

The Sleeve operation, was devised because, it was considered that amputation of cervix in the Manchester repair was a significant impediment to future fertility (Fisher, 1951). Manchester repair should be preferred in women who are multiparas, and it is unlikely that many wish to conceive again. Sleeve operation is superior to the Manchester repair in maintenance of fertility and the ability of the woman to have a normal vaginal delivery (Gautam, 1992).

Nadkarni's sleeve surgery basically involves removal of the middle column of the cervix, not the whole cervix. Thus this operation retains the external so and portiovaginalis. The profertility transformation zone and mucus secreting endocervical canal remains intact and functional. Essentially, the cervix remains untouched and only the excess is trimmed. Therefore, it offers great advantage to a woman keen on fertility. As such,the cervix remains anatomically and functionally intact. It is expected that this cervix will not hinder future pregnancy (Kristina Crafoord *et al.*, 2006),

### Conclusion

This interesting procedure, though done uncommonly, is worth considering, in the appropriately selected patient, as a viable alternative to the well-known Fothergill's – Manchester operation. Reporting of such cases in literature, by means of publications, is encouraged, to study it further. Perhaps, it could become the treatment of choice, for women with long cervices, interested in retaining their uteri, either for future fertility or otherwise!

#### REFERENCES

Christine C. Skiadas, Donald P. Goldstein, Marc R. Laufer, 2006. The Manchester-Fothergill Procedure as a Fertility Sparing Alternative for Pelvic Organ Prolapse in Young *Women Journal of Pediatric and Adolescent Gynecology*, Volume 19, Issue 2, Pages 89–93, April 2006.

- Crafoord K, Sydsjö A, Nilsson K and Kjølhede P 2006. Primary surgery of genital prolapse: a shift in treatment tradition Acta Obstetricia et Gynecologica Scandinavica Volume 85, Issue 9, pages 1104–1108, September 2006
- de Boer TA., Milani AL., Kluivers KB., Withagen MI. and Vierhout ME. 2009. The effectiveness of surgical correction of uterine prolapse: cervical amputation with uterosacral ligament plication (modified Manchester) versus vaginal hysterectomy with high uterosacral ligament plication. *Int Urogynecol J Pelvic Floor Dysfunct*, 20:1313–1319.
- De Lancey J, Richardson 2010. A Anatomy of genial support. In: Benson J (ed) Female pelvic floor disorders. Norton Medical Books, New York.
- Fisher, J. 1951. The effect of amputation of the cervix uteri upon subsequent parturition. *Am J Obstet Gynecol.*, 62.
- Gautam N. Allahbadia 1992. Reproductive Performance Following Sleeve Excision Anastomosis Operation for Genital Prolapse Australian and New Zealand, *Journal of Obstetrics and Gynaecology*, Volume 32, Issue 2, pages 149–153, May 1992.

- Hagen S., Stark D., Maher C. and Adams E. 2008. Conservative management of pelvic organ prolapse in women. Cochrane Database Syst Rev: CD003882.
- Maher C., Feiner B., Baessler K., Adams EJ., Hagen S. and Glazener CM. 2010. Surgical management of pelvic organ prolapse in women. Cochrane Database Syst Rev: CD004014.
- Rogers, RM., Richardson, AC. 2003. Clinical evaluation of pelvic support defects with anatomic correlations. In: Bent, AE., Ostergard, DR., Cundiff, GW., Swift, SE., editors. Ostergard's Urogynecology and Pelvic Floor Dysfunction.
- Tipton, R. and Atkin, P. 1970. Uterine disease after the Manchester repair operation. J Obstet Gynaecol Br Commonw., 77: 852, 1970
- Valecha SM, Dhingra D 2014. A Systematic Review of A Series of Cases of Vaginal Vault Prolapse Treated With Sacrospinous Ligament Fixation *Global Journal For Research Analysis*, Vol. 3 Issue-9 Sept. 2014
- Valecha SM, Dhingra D 2014. Unilateral Sacrospinous Colpohysteropexy Uterus Preserving Surgery for Uterovaginal Prolapse. *Medical Science*, 5(18), 77-80
- Valecha SM, Dhingra D A Prospective Observational Study of Sacrospinous Ligament Fixation. American Journal of Advanced Drug Delivery, Volume 2 Issue 4, 493-502

\*\*\*\*\*\*